Clinical Reviews in Allergy & Immunology
https://doi.org/10.1007/s12016-018-8690-3

Allergic and Immunologic Perspectives of Inflammatory Bowel Disease

Kofi Clarke [1,2] · Jayakrishna Chintanaboina [2]

© Springer Science+Business Media, LLC, part of Springer Nature 2018

Abstract

Inflammatory bowel disease (IBD) is a chronic immune-mediated inflammatory condition primarily involving the gastrointestinal tract. It includes Crohn's disease (CD), ulcerative colitis (UC), and a less common phenotype—indeterminate colitis. It is thought to result from a complex interplay of environmental, microbial, and host factors including genetic factors, although the exact mechanism is not known. Dietary factors have been shown to play a role in the pathogenesis of IBD and can potentially alter the intestinal microbiota as well as disrupt the immune function in the gut. CD is characterized by transmural inflammation, sometimes associated with granulomatous lesions, and involves the entire gastrointestinal tract but often spares the rectum. UC is characterized by mucosal inflammation typically confined to the colon and rectum. Although IBD is mostly seen in western world, recent data suggests that the incidence and prevalence are increasing worldwide. Enteral nutrition has been shown to be effective in inducing remission in pediatric population with CD; however, there is mixed data in adult population. Nutritional deficiencies such as vitamin D and zinc deficiency are often noted in IBD patients. Several extraintestinal manifestations are noted in patients with IBD. Some of them parallel with the disease activity and others are independent of the disease course. Assessment of IBD disease activity clinically, radiologically, if indicated, biochemically and endoscopically is important to guide therapy in IBD. To ensure comprehensive care, it is important to assess associated conditions such as nutritional and psychological well-being, as well as age appropriate health maintenance status prior to starting treatment for IBD. Several biologic agents including anti-tumor necrosis factor alpha (anti-TNF-α) drugs, anti-integrins, and antibodies to the p40 subunit of IL12/23 are approved for induction and maintenance of remission of IBD. Steroids are also often used for induction. Anti-metabolites and thiopurines are also useful either as monotherapy or in combination regimens. Potential side effects of anti-TNF-α drugs such as serious infections, malignancy, worsening of heart failure, and infusion-related reactions should be considered prior to starting these drugs. Anti-TNF-α drugs with or without immunomodulators (azathioprine, 6-mercaptopurine, methotrexate) are often used for the induction and maintenance of remission. Treating to target of endoscopic and clinical remission provides the best long-term outcomes. Our knowledge and understanding of IBD has grown significantly. However, there are several unanswered questions on pathogenesis, disease behavior, and drivers of inflammation in various patient subgroups which require further research.

Keywords Colitis · Nutritional deficiencies · Enteral nutrition · Granulomatous cheilitis · Melkersson-Rosenthal syndrome · Tumor necrosis factor · Sweet syndrome

Introduction

Inflammatory bowel disease (IBD) is an immune-mediated condition primarily of the gastrointestinal tract, characterized by chronic inflammation. While there are several postulated mechanisms responsible for the pathophysiology, it is generally considered to be the result of dysbiosis of the gut microbiome resulting in an altered immunological balance in the intestinal mucosa [1].

The major phenotypes of IBD are Crohn's disease (CD) and ulcerative colitis (UC). A third less common clinical phenotype is indeterminate colitis, which accounts for 10–15% of all the IBD cases. CD is characterized by transmural inflammation with granulomatous lesions seen in varying proportions and can

✉ Kofi Clarke
kclarke@pennstatehealth.psu.edu

Jayakrishna Chintanaboina
jchintanaboina@pennstatehealth.psu.edu

[1] Milton S Hershey Medical Center, Penn State College of Medicine, 500 University Dr, Hershey, PA 17033, USA

[2] Division of Gastroenterology and Hepatology, Penn State Milton S Hershey Medical Center, 500 University Dr, Hershey, PA 17033, USA

Published online: 12 May 2018

involve the entire gastrointestinal (GI) tract. UC is characterized by mucosal inflammation typically involving the colon and rectum. Indeterminate colitis meets criteria for IBD based on clinical, endoscopic, and pathologic data; however, it does not have characteristic features that allow classification into either CD or UC phenotypes. Recent studies show that the prevalence of CD and UC has been increasing worldwide including Far East [2].

Although the exact etiological mechanism of IBD is not known, several studies have shown a complex interplay of environmental, microbial, and host factors including genetic factors that predisposes to IBD. Environmental and microbial factors are usually considered modifiable, and theoretically, prevention of IBD could potentially be achieved by targeting these factors [3–5]. Diet is considered to be an important environmental factor as it can also affect the composition of intestinal microbiota [6]. Several genetic association studies have identified over 200 genetic risk loci in IBD and the role of immune dysregulation in the development of IBD [7].

In this review, we discuss the pathophysiology, role of immune system in the pathogenesis of IBD, dietary factors associated with IBD, and some extraintestinal manifestations that are likely allergy mediated. We also highlight the role of newer biologic therapies in the treatment of IBD and their potential side effects.

Epidemiology

A systematic review of over 200 population-based studies has defined the disease distribution worldwide [8]. The western world is considered to have highest distribution of the IBD with prevalence up to 0.5% of the general population and incidence ranging from 10 to 30 per 100,000 [9]. While the annual incidence of UC and CD in North America varies from 0 to 19.2 per 100,000 and 0–20.2 per 100,000, respectively, the prevalence of UC and CD in North America is 37.5–248.6 per 100,000 and 16.7–318.5 per 100,000, respectively [8]. When the adjusted prevalence rates for IBD in Olmsted County, Minnesota, USA from January 2011 are extrapolated to the most recent US Census, there are approximately 1.6 million persons with IBD in the USA [10]. CD and UC are equally distributed in North America; however, Europe has higher prevalence of UC than CD [8]. There is also disease variation in a geographical pattern with respect to latitudes, with a higher incidence of CD noted in northern latitudes than in southern latitudes [11]. Furthermore, IBD is also noted to be more common in urban population than the rural population.

Pathophysiology

While definitive/classic CD and UC colitis are at the respective ends of the spectrum of IBD, the clinical presentation of these two diseases may vary depending on the location and severity of the disease.

Crohn's Disease

CD can involve the entire GI tract from mouth to the perianal area. It is characterized by "skip" lesions with characteristic normal mucosa between the areas of inflammation. The most common area of involvement in the GI tract is the distal small bowel (ileum), which is seen in approximately 80% of patients. Approximately 50% of the CD patients have ileocolitis, another one third of the patients have perianal disease, and 5–15% of them have predominantly upper GI tract involvement typically the mouth or gastroduodenal area [12]. Although rectal sparing is considered typical of CD, the rectum is involved in about 20% of the CD patients. The clinical manifestations of CD are more variable and protean compared to UC. This may be attributable to the characteristic transmural inflammation of the GI tract and perhaps the varying locations of the disease throughout the GI tract [13, 14]. Common symptoms of CD include abdominal pain, fatigue, chronic diarrhea with or without bleeding, weight loss, anemia, and fever [15]. The chronic transmural inflammation in CD can lead to fibrosis, strictures, and fistulas.

Ulcerative Colitis

UC is characterized by inflammation of the colonic mucosa, commonly involving the rectum. It may extend in a proximal and continuous fashion to involve the entire length of the colon. UC involves only rectum in about 25% of the cases, and the entire colon (pancolitis) is involved in about 10% of cases. Disease not extending beyond the splenic flexure is described as left-sided disease, while disease extending more proximally is described as extensive disease. In contrast to CD, there are usually no skip lesions in UC. However, in cases of partial response to therapy in UC, some colonic areas may appear healed and look normal. The distal terminal ileum may appear inflamed, typically with superficial changes on histology. This phenomenon known as backwash ileitis may occasionally mimic CD. The colonic inflammation can eventually lead to ulceration, edema, bleeding, anemia, dehydration, infections, and electrolyte imbalance [16]. The chronic mucosal inflammation in the colon can lead to the formation of pseudopolyps and sometimes a rigid colon without haustral markings known as lead-pipe appearance, which is noted on a barium enema study.

Pathogenesis

Although the exact mechanism leading to the clinical manifestation of IBD is unclear, it is believed to be the result of

immune dysregulation in the GI tract as a result of a complex interplay between environmental and microbial factors in a genetically susceptible host. There is disruption of local immunity in the mucosal layer of the intestine, which is constituted by gut associated lymphoid tissue (GALT), in IBD patients. GALT includes lymph nodes, lymphoid follicles, and Payer's patches [17]. Several cells in the intestinal epithelial cell layer including Paneth cells, M cells, enterocytes, goblet cells, and neuroendocrine cells help separate the gut pathogens from the subepithelial lamina propria [18, 19].

A mucus layer covers the outer epithelial surface to protect the mucosa. This mucus layer is mostly composed of mucin produced by goblet cells, defensins produced by Paneth cells, and phosphatidylcholine (lecithin), which is abundant in the colon. The mucus layer has an outer loose permeable layer with commensal bacterial and an inner firm and sterile mucus layer that is in contact with the intestinal epithelium [20]. Any pathway with a genetic predisposition or environmental related stressful mechanism that leads to depletion of the mucus can lead to higher exposure of gut pathogens to intestinal mucosa. This can lead to increased chronic intestinal inflammation which is known to play a role in the pathogenesis of IBD, particularly in patients with UC [21].

The integrity of the intestinal epithelial barrier is maintained by adherens junctions, tight junctions, and desmosomes, which form the intercellular apical junction complex. Some studies have shown that increased intestinal permeability and defective epithelial barrier may play a role in the pathogenesis of IBD [22]. Other animal studies have showed that mice with defective intestinal epithelial barrier and permeability have increased tendency to develop spontaneous colitis [23–25]. The main components of adherens junctions and tight junctions in the intestinal epithelium that potentially play a role in the pathogenesis of IBD, in particular UC, include E-cadherin encoded by CDH1, LAMB1 (a laminin), and GNA 12 (encodes for a GTPase) [26, 27].

Intestinal epithelial cells, in addition to formation of a physical barrier, secrete several anti-microbial peptides such as α-defensins (produced by Paneth cells) and β-defensins both intra- and extracellularly. A defective or decreased expression of these peptides has been shown to occur in the inflamed colon and ileum of CD patients [28, 29]. Paneth cells also secrete NOD2, which is encoded by a gene that is strongly associated with CD. This was the first gene to be identified to confer risk for the development of CD [30, 31].

In addition to the intact intestinal epithelium as an effective barrier, the innate and acquired immune systems play a major role against toxins or pathogens. The innate immune system provides the initial foreign body response by activating the myeloid-derived cells, lymphoid cells, and natural killer cells. Myeloid-derived cells are composed of neutrophils, monocytes, macrophages, and dendritic cells (DCs). The adaptive immune system confers specific immunity against foreign antigens by activating the B lymphocytes (humoral immunity) and T lymphocytes (cell-mediated immunity) in association with antigen-presenting cells (APCs) and the major histocompatibility complex (MHC) [21]. Autophagy is a cellular process of clearing the degraded organelles such as mitochondria, endoplasmic reticulum, peroxisomes, and intracellular pathogens. It involves antigen processing and cell signaling with T cell homeostasis [32]. Any alterations in the autophagy can lead to reduced clearance of gut pathogens that can potentially contribute to IBD in genetically susceptible hosts [33]. Stress or starvation can trigger autophagy, which helps to reutilize essential amino acids and cellular proteins. Mutations in ATG16L1 and IRGM genes, involved in autophagy, have shown to be associated with CD [34, 35].

Innate immunity is non-specific and confers the first line of defense against foreign antigens. It initiates rapid inflammatory response by activating specific cells. The dendritic cells are a type of APCs which activates T cells and in turn the adaptive immune response. Increased levels of cytokines are produced in the lamina propria by myeloid cells with "inflammatory" phenotype in the IBD patients [36–38].

The adaptive immune system on the other hand is highly specific and consists of B and T lymphocytes. It confers long-lasting immunity. B lymphocytes mediate humoral immunity within the gut and secrete antibodies, mostly immunoglobulin A (IgA). T lymphocytes mediate cellular immunity which is a key player within the adaptive immune system. It responds to toxins or pathogens by working in conjunction with the "professional" APCs (including dendritic cells, macrophages, etc.) and the major histocompatibility complex (MHC). In order to clear specific pathogens, Th0 cells are activated and can differentiate into Th1 or Th2 or Th17 cells. While the clearance of intracellular microorganisms is regulated by Th1 cells, extracellular pathogens are cleared by Th17. Th2 cells mediate allergic reactions and are also protective against foreign toxins [39, 40]. Any abnormal T cell response with overproduction of cytokines and chemokines by the activated T cell subsets can lead to chronic intestinal inflammation. The main target of immunomodulating drugs in the treatment of IBD is the adaptive immunity.

Several pro-inflammatory cytokines have been identified in the inflamed intestines of patients with CD and UC. The primary mechanism of corticosteroids in the treatment of IBD is the suppression of pro-inflammatory cytokines, such as tumor necrotic factor-α and IL-1β, and regulation of T helper cell differentiation and type 1 interferon production [41].

Various cytokines are produced by the T cell subsets which help in the triggering of immune response against foreign pathogens or toxins. IL-12 induces Th1 cells, which in turn produce large quantities of interferon (IFN)-gamma and tumor necrosis factor (TNF), which has been noted in both human studies and mouse models of chronic colitis [39, 42–44]. This finding led to the development of anti-TNF therapy for CD

[45]. Increased mucosal levels of IL-12 can lead to abnormal Th1 immune response, which may cause intestinal inflammation in CD [46, 47]. Th17 cells facilitate production of several cytokines such as IL-17A, IL-17F, IL-21, and IL-22 [48]. IL-21 and IL-2 that are produced by Th17 are shown to be in high concentrations in the inflamed mucosa of IBD patients [49, 50].

There are several genetic susceptibility markers identified in patients with CD. A combination of genetic susceptibility, interplay of environmental factors, and alterations in the intestinal microbiome all contribute to the development of CD.

Intestinal Microbiota

Gut microbes are important in the regulation and development of the immune system as has been shown in several animal models. Intestinal microbial colonization starts at birth, rapidly changes during the first year of life, and becomes relatively functionally stable at the age of about 2 years [51]. A high microbial concentration is noted in the distal ileum and colon. The fecal microbiota is usually fairly stable over a period of time in adulthood; however, it can change in response to environmental factors and certain diseases [52]. Dietary factors, antibiotic usage during childhood, and helminth exposure are the important environmental factors that have been shown to influence the intestinal microbiota [53–55]. Any dysregulation in the bidirectional host-microbial interaction can lead to intestinal inflammation [56, 57].

Alterations in the diversity, density, and function of intestinal microbiota have been described in the patients with IBD [58, 59]. Some studies have shown that there is significant reduction in the diversity of the stool microbiome, particularly during the early course of Crohn's disease in the pediatric population [60, 61]. Moustafa et al. showed that IBD patients had significant stool microbiome dysbiosis compared to healthy controls. There was loss of a diversified core microbiome, depletion of specific bacteria, and enrichment of specific bacteria and virulence factors in the stool microbiome [62]. However, it is not clear if this alteration in the microbiome is the primary driver of the development of IBD or the result of the intestinal inflammation in IBD. This phenomenon has also been noted in the pediatric population early during the course of the disease.

Few studies have shown increased concentrations of the bacteria with pro-inflammatory properties such as enteroadherent and invasive *Escherichia coli* in the fecal microbiota of patients with IBD compared to healthy controls [51, 63]. The microbiota in patients who have undergone an ileal pouch-anal anastomosis (IPAA) surgery for UC and its association with pouch inflammation (pouchitis) has also been studied [64, 65]. Patients with familial adenomatous polyposis who undergo IPAA never develop pouchitis, unlike patients with UC. The exact cause of this is unknown although changes in the dynamics of the intestinal microbiota in these two groups of patients may possibly play a role.

Dietary Factors in IBD

The role of food in IBD pathogenesis and treatment has been extensively studied in several epidemiologic studies. Some of these studies have shown that enteral nutrition can induce clinical and endoscopic remission [66]. Dietary nutrients studied in IBD are usually classified in to fats, proteins, carbohydrates, vitamins, and minerals. Several dietary nutrients such as vitamins, amino acids, and fatty acids (short-chain fatty acids, SCFAs) have been shown to help regulate the mucosal immune function. These nutrients are influenced by the gut microbiota [67]. Patients with CD are at increased risk of malnutrition even when the disease is quiescent; however, UC patients develop malnutrition only when there is active disease [68]. Hence, it is very important to assess the nutritional status of CD patients at a regular interval and treat nutrient deficiencies to prevent malnutrition and its complications such as osteoporosis, anemia, and growth failure. There is also the risk of vitamin and micronutrient malabsorption secondary to disease location with or without surgical resections in patients with CD. Patients with distal ileal stricturing disease and or surgical resections of the distal ileum are at risk of vitamin B12 deficiency.

Several observational studies have been performed to assess the dietary patterns that are associated with increased risk of IBD. Dietary changes accompanied by a westernized lifestyle could be an important environmental factor in the development of CD. Although the exact mechanism of interaction between various foods and the development of IBD is not known, patients on high sugar, low fiber, and high fat are found to be more susceptible to IBD [6].

The role of nutrition in pediatric IBD has been extensively studied. Pediatric IBD patients are at increased risk of delayed development and nutritional deficiencies. Breast feeding is the only nutritional intervention that has been shown to decrease the risk for CD and UC [69]. Breast milk potentially alters the intestinal microbiota in the neonates.

Although enteral diet has been recommended and shown to be effective in pediatric CD patients, corticosteroids are more effective than enteral diet therapy in adults [70]. Enteral therapy has been used as a primary therapy for the treatment of CD although the major disadvantage is its unpalatability leading to non-compliance. The role of enteral therapy in CD is discussed in the later sections of this article.

A nested matched case–control study, within a large prospective multinational EPIC (European Prospective Investigation into Cancer and Nutrition) study with 366,351 participants, showed that a diet with high consumption of sugar and soft drinks and low consumption of vegetables was associated with an increased risk of developing UC.

[71]. Another nested case–control analysis among the participants within the EPIC study showed that higher docosahexaenoic acid (DHA) intake was inversely associated with the development of CD [72].

IBD developed in 77 subjects in a large French prospective study of 67, 581 middle-aged women with a mean-time follow-up of 10.4 years [73]. In this study, a higher risk of IBD was associated with high total animal protein intake, specifically meat, fish, and seafood, but no increased risk with eggs or dairy products. There was also a positive association between total polyunsaturated fatty acid (PUFA) consumption and the risk of developing IBD [73].

The risk of UC and CD was assessed among 170, 805 women enrolled in Nurses' Health study where Cox proportional model was used for adjusting for potential confounders [74]. A greater intake of long-chain n-3 PUFA was associated with a lower risk of UC; however, higher intake of trans-unsaturated fatty acids was associated with increased risk of UC. In contrast, intake of total fat, saturated fats, unsaturated fats, and n-6 and n-3 polyunsaturated fatty acids (PUFA) were not associated with the risk of CD or UC [74].

Nutritional Deficiencies

Patients with IBD are at increased risk of nutritional deficiencies. This is particularly true in patients with CD. This may be due to decreased nutrient intake associated with sitophobia or increased losses and/or decreased absorption. The common micronutrient deficiencies noted in IBD include water-soluble and fat-soluble vitamins and several minerals including iron, zinc, selenium, and calcium.

The common water-soluble vitamin deficiencies noted in IBD patients include folate deficiency and vitamin B12 deficiency. Folate deficiency is mostly attributed to the drugs used in the treatment of IBD. Culprit drugs include sulfasalazine and methotrexate. These drugs often exacerbate the preexisting folate deficiency resulting from decreased oral folic acid intake [75]. The sulfa moiety in sulfasalazine can bind folate in the gut lumen, thereby decreasing its absorption. Patients on sulfasalazine should be supplemented with oral folic acid 1 mg daily. Pregnant women receiving sulfasalazine should receive higher doses of folic acid at 2 mg daily. Methotrexate is a folic acid antagonist, which is absolutely contraindicated in pregnancy. In a study of IBD patients with hyperhomocysteinemia, folate deficiency was associated with increased risk of colorectal cancer [76].

Vitamin D is the most common fat soluble vitamin deficiency seen in IBD patients. A large meta-analysis showed that patients with IBD had 64% higher odds of vitamin D deficiency than controls (OR = 1.64; 95% confidence interval, 1.30–2.08; $I = 7\%$; $P < 0.0001$) [77]. Patients with UC had two times higher risk of vitamin D deficiency than normal controls [77]. Vitamin D has been shown to play an important role in the innate immunity [78]. Vitamin D receptors (VDR) have been found in several immune cells including T cells (CD4+ and CD8+), B cells, neutrophils, macrophages, and antigen-presenting cells. It enhances the anti-inflammatory properties such as phagocytosis, chemotactic response, and production of anti-microbial proteins (such as cathelicidin) and also helps to downregulate the production of pro-inflammatory cytokines including IL-1, IL-6, IL-8, and TNF-α [79, 80]. Garg et al. reported that vitamin D may have an important immunomodulatory role in IBD as their levels had strong inverse correlation with intestinal inflammation, which was independent of potential malabsorption, sunlight exposure, total vitamin D intake, and obesity [81]. A recent 5-year follow-up longitudinal study with 965 IBD patients showed that 30% had low mean vitamin D levels, which was associated with higher morbidity and mortality [82]. Whether vitamin D deficiency is a precursor of IBD or a result of ongoing intestinal inflammation in IBD is a question of ongoing research.

Zinc is an essential trace element that is absorbed in the small intestine. Zinc deficiency is often seen in patients with chronic diarrhea and IBD. Zinc serves as a cofactor for several enzymes and plays a crucial role in tissue healing and immune function. An experimental human model showed that zinc deficiency leads to decreased products of Th1 cells, i.e., interferon-gamma and IL-2 [83]. Zinc deficiency often occurs in IBD patients due to decreased oral intake, malabsorption, and/or previous small bowel resections. The prevalence of zinc deficiency in IBD ranges between 15 and 40% [84, 85]. A large prospective single center cohort study involving 773 CD patients and 223 UC patients showed that serum zinc deficiency in IBD patients is more likely to have adverse disease-specific outcomes, which improve with normalization of the zinc levels [86]. Another prospective cohort study from Nurses' Health Study 1 and Nurses' Health Study II involving 170,776 women, who were followed for 26 years, showed that zinc intake was inversely associated with CD but not UC [87]. The association was stronger in patients with CD for dietary zinc (hazard ratio, HR 0.63, 95% CI, 0.43–0.93) compared to zinc supplements [87]. A total of 269 incident cases of CD and 338 incident cases of UC were noted in this study.

Other common vitamin deficiencies noted in IBD include vitamin A, vitamin B12, vitamin E, and vitamin K deficiencies. Other mineral deficiencies that have been reported include iron, magnesium, and selenium. The clinical manifestations of these nutritional deficiencies are listed in Table 1.

Enteral Nutrition for the Treatment of IBD

Data on the use of enteral nutrition (EN) for induction and remission of active CD in children remains controversial. Several of the studies on the use of enteral nutrition (EN) have compared their efficacy to steroids. In this section, we review

Table 1 Nutritional deficiencies and their clinical manifestations in IBD

Nutritional deficiency	Common clinical manifestations
Vitamin B12	Macrocytic anemia, pancytopenia, glossitis, neuropsychiatric changes—paresthesias, gait disturbances, subacute combined degeneration of the spine, depression, dementia, psychosis
Vitamin D	Osteomalacia, bone fractures, secondary hyperparathyroidism, bone pain, muscle weakness
Vitamin A	Night blindness, corneal xerosis, Bitot's spots, keratomalacia, poor bone growth
Vitamin K	Hypocoagulable state (easy bruisability, mucosal bleeding, etc.)
Vitamin E	Hemolytic anemia, Brown bowel syndrome, neuromuscular disorders—ataxia, hyporeflexia, skeletal myopathy, pigmented retinopathy
Folate	Macrocytic anemia
Zinc	Diarrhea, acrodermatitis enteropathica, night blindness, glossitis, depression, immune dysfunction, nystagmus, hypogonadism, delayed wound healing
Selenium	Cardiomyopathy (Keshan disease), skeletal muscle dysfunction, macrocytosis, immune dysfunction
Iron	Microcytic anemia, impaired neurocognitive development
Magnesium	Refractory hypokalemia, neuromuscular disturbances, ventricular arrhythmias

IBD inflammatory bowel disease

the available literature on use of EN in both pediatric and adult patients with CD.

Steroid therapy may have a role in the treatment of patients with acute CD. Its use is limited by significant side effect profile especially in children in whom it has been associated with developmental delay and delayed puberty. A meta-analysis involving 11 randomized control trials (RCTs) with 394 children studied the efficacy of corticosteroid therapy and EN for induction of remission in active CD in pediatric patients [88]. In this meta-analysis, seven RCTs ($n = 204$) compared EN with corticosteroid therapy and four RCTs ($n = 190$) compared total EN regimen with partial EN regimen. Analysis of the pooled results of four RCTs ($n = 144$) showed no significant difference in the remission rates between EN and corticosteroid groups (relative risk, RR 0.97, 95% CI 0.7–1.4, random effect model). One RCT ($n = 50$) showed a significant higher remission rates in patients receiving total EN compared to those receiving partial EN.

A large Cochrane database meta-analysis involving 15 trials compared different formulations of EN and 8 trials compared EN to steroid therapy for the induction of remission of active CD [66]. The results showed that corticosteroids were more effective than EN at inducing remission of active CD, and protein composition in the EN formulas did not influence the effectiveness of EN in the treatment of active CD. Several biologic therapies and immunomodulatory agents have been used effectively to induce and maintain remission in CD either as monotherapy or as part of combination therapy.

The role of EN in maintaining remission is still unclear. Another systematic review of two RCTs showed that supplementary EN may be effective for maintenance of remission in CD [89]. EN could be considered an alternative or as an adjunct to drug therapy for maintenance of remission in CD. Furthermore, a review of seven prospective cohort studies including three RCTs showed that EN is useful for the maintenance of remission in patients with quiescent CD [90]. There was similar efficacy between elemental and polymeric diets for the maintenance of clinical remission and for allowing tapering and cessation of steroid therapy [88].

EN is recommended as primary therapy as part of the European guidelines for the treatment of active CD in children [91]. A recent Japanese retrospective study on 58 newly diagnosed pediatric CD patients showed that EN with aminosalicylates is effective for maintaining remission and decreasing the rate of intestinal surgery [92]. None of the patients in this study received corticosteroids, immunomodulators, or biologic therapy until relapse, which occurred in 43% of the patients with a median duration of remission of 32.4 months. A retrospective single-center analysis of 94 pediatric patients with active CD showed that exclusive EN induces remission; however, the efficacy of EN tends to decrease with a second course of EN [93]. The presence of NOD2 genotype has been shown to be a predictor of higher relapse rates in this study [93].

Although there is data to support the use of exclusive EN as a primary therapy to treat active CD in pediatric patients, this intervention is not routinely utilized in adults. A review of 11 studies directly comparing exclusive EN and corticosteroid therapy in adults with active CD showed that exclusive EN may only benefit a subset of adult patients with newly diagnosed and treatment naïve active CD, although poor compliance with exclusive EN due to unpalatability was noted in half of these studies [94]. A recent study on 41 adult patients with active CD with complications including intestinal fistula, abscess, or strictures showed that exclusive EN is effective in inducing early clinical remission, mucosal healing, promoting fistula closure, and decreasing the abscess size [95].

Overall, the data on the use of EN for CD shows more favorable results in the pediatric population. In adults, it may have some benefits in specific circumstances if tolerated; more vigorous studies are needed in adult patients with CD.

Extraintestinal Manifestations of IBD

There are several extraintestinal manifestations (EIMs) of varying severity associated with IBD. The mechanism and exact prevalence of these EIMs have not been extensively studied. Some of the EIMs parallel to the disease activity and others run an independent course (Table 2).

A population-based cohort study showed that a total of 6.2% of the IBD patients had at least one of six major EIM, and 0.3% had multiple EIMs [96]. Although the exact pathogenesis of EIMs in IBD is unknown, it has been suggested to be an immune-complex-mediated inflammation and often associated with major histocompatibility complex loci [97, 98].

In this section, we highlight aspects of the more challenging EIMs and discuss the available literature.

Pyoderma Gangrenosum

Pyoderma gangrenosum (PG) is a rare neutrophilic dermatosis characterized by an inflammatory papule or pustule progressing to a painful necrotic ulcer with a violaceous undermined border and a purulent base (Fig. 1). The incidence of PG is estimated to be 3–10 cases per million per year [99], occurring most commonly between ages 20 and 50 years. It occurs in patients with IBD, hematological disorders, and arthritis. A large National Inpatient Sample database analysis of 2273 adult patients with pyoderma gangrenosum (PG) showed that a total of 74 patients (3.2%) died during the hospitalization [100]. The primary factors associated with the

Table 2 Activity of EIMs in relation to the IBD activity

EIM	Parallel course of IBD	Independent of IBD activity
Erythema nodosum	XXXX	
Pyoderma gangrenosum		XXXX
Peripheral arthropathy	XXXX (type 1 arthropathy, ≤ 6 joints involved)	XXXX (type 2 arthropathy, polyarticular)
Axial arthropathy		XXXX
Uveitis	X	XXXX
Episcleritis	XXXX	
Primary sclerosing cholangitis	X	XXXX
Oral aphthous ulcers	XXXX	
Sweet syndrome	XXXX	

EIM extraintestinal manifestations, *IBD* inflammatory bowel disease, *X* strength of association



Fig. 1 Peristomal pyoderma gangrenosum. Image reproduced with permission from Jeffrey P Callen, MD, University of Louisville School of Medicine, published by Medscape Drugs & Diseases (https://emedicine.medscape.com/), Pyoderma Gangrenosum, 2017, available at: https://emedicine.medscape.com/article/1123821-overview

pathogenesis of PG include neutrophil function abnormalities, genetic alterations based on the reports of familial PG cases, and systemic inflammation with dysregulation of the innate immune system.

The major subtypes of PG are ulcerative PG (classic), bullous PG (atypical), pustular PG, and vegetative PG [101]. IBD patients usually develop pustular PG characterized by painful pustules surrounded by erythema. Other disease states or syndromes associated with PG are PAPA syndrome (autosomal dominant disorder characterized by Pyogenic Arthritis, PG, and Acne), PAPASH syndrome (Pyogenic Arthritis, PG, Acne, and Suppurative Hidradenitis), and PASH syndrome (PG, Acne, and Suppurative Hidradenitis). PAPA and PAPASH have been reported to have the gene mutation in PSTPIP1 [102, 103].

Diagnosis is based on clinical, pathologic, and laboratory findings, although there are no definite characteristic or pathognomonic findings for PG. A rapidly progressive painful, necrotic ulcer with a violaceous, and undermined border should raise the suspicion for PG once other cutaneous disorders are ruled out. Pain is often out of proportion to the size and appearance of the ulcer, and it can be associated with fever. PG is often associated with pathergy, which is an exaggerated skin injury in response to minor inciting trauma, either iatrogenic or accidental. A retrospective study of 103 PG patients showed that 31% had pathergy, 34% had IBD, and the mortality rate during the 8-year study period was 16% [104].

A recent retrospective study compared several procedures to 166 PG patients. It showed that compared with skin biopsy, small open surgical procedures [adjusted odds ratio (aOR) of 8.65 (95% confidence interval, 1.55–48.33)], large open surgical procedures [aOR of 5.97 (95% CI, 1.70–21.00)], Mohs micrographic surgery/skin excision [aOR of 5.97 (95% CI, 1.70–21.00)], and chronicity of PG at the time of procedure [aOR of 4.58 (95% CI, 1.72–12.22)] are associated with

recurrence or exacerbation of PG [104]. Immunosuppression, time elapsed since the original PG diagnosis, and procedure location did not significantly influence the risk of PG recurrence or exacerbation [105].

A novel diagnostic tool, the PARACELSUS score, has been proposed recently for PG based on a retrospective study of 60 PG patients and 50 controls [106]. Major diagnostic criteria include rapidly progressing disease, assessment (absence) of relevant differential diagnoses, and reddish-violaceous wound border. Minor criteria include amelioration by immunosuppressant drugs, characteristically irregular shape of ulceration, extreme pain > 4/10 on visual analogue scale, and localization of lesion at site of trauma. Three additional criteria include suppurative inflammation in histopathology, undermined wound margins, as well as concomitant systemic disease. A total score of ten points or higher indicates a high likelihood of PG and differentiates PG from chronic venous leg ulcers [106].

Treatment of PG is best done in a multidisciplinary and multimodality approach based on the size and severity of the lesion. Local wound care should be used to facilitate healing of the lesion. Surgery is performed only in select cases due to the risk of pathergy. Infliximab has been reported to suppress pathergy in a PG patient allowing for a successful tendon surgery [107]. Local corticosteroids (clobetasol propionate) and calcineurin inhibitors (topical tacrolimus) are often used as primary and adjunctive therapies in limited PG [108]. While systemic corticosteroids are the first-line agents for treatment of extensive PG, systemic cyclosporine can be used as an alternative first-line agent in patients who cannot tolerate or fail corticosteroid therapy [109].

A randomized, double-blind, placebo-controlled trial of 30 patients showed that infliximab infusion at 5 mg/kg was superior to placebo in the treatment of PG [110]. Although the efficacy data is limited, intravenous immune globulin (IVIG) has been shown to be a treatment option in refractory PG that does not respond to other medications [111].

Pyostomatitis–Pyodermatitis Vegetans

Pyostomatitis–pyodermatitis vegetans (PPV) is a rare mucocutaneous inflammatory disease associated with inflammatory bowel disease. The oral manifestations are referred to as pyostomatitis vegetans (PSV) and the skin manifestations as pyodermatitis vegetans (PDV) (Fig. 2). PPV has a strong association with IBD [112]. A retrospective review of seven PPV cases showed that PPV was associated with IBD and primary sclerosing cholangitis and may precede gastrointestinal symptoms of IBD [113]. Although it resembles pemphigus vegetans, histology of PPV lesions typically shows eosinophilic spongiosis with eosinophilic microabscesses and pseudoepitheliomatous hyperplasia. In addition, there is a negative direct immunofluorescence. These unique



Fig. 2 Pyoderma Vegetans. Image reproduced with permission from Robert A Schwartz, MD, MH, Rutgers New Jersey Medical School, published by Medscape Drugs & Diseases (https://emedicine.medscape.com/), Pyoderma Vegetans, 2017, available at: https://emedicine.medscape.com/article/1055728-overview

characteristics can help differentiate it from pemphigus vegetans [114]. Furthermore, acanthosis and hyperkeratosis of the epithelium with underlying connective tissue containing a dense lymphocytic, neutrophilic, and eosinophilic infiltrate can be seen as well [115].

The exact pathogenesis of PPV is not known. Postulated etiological pathways including microbial infections as the cause of this condition have been proposed. However, cultures obtained from the oral and/or skin lesions are usually negative [116]. An immunological component with a rise in peripheral blood lymphocytes and eosinophils has been proposed in the pathogenesis of PPV [115]. However, there is lack of data supporting this line of thinking.

Treatment of co-existing IBD medically or surgically (colectomy) usually helps in controlling the oral and skin lesions of PPV. In the absence of IBD, topical corticosteroids are often helpful in treating these lesions [117]. Systemic corticosteroids [118], dapsone [112], sulfasalazine [119], and sulfamethoxypyridazine [116] may be useful in the treatment of PPV, although the supportive data for these drugs is only based on case reports.

Sweet Syndrome

Sweet syndrome is a neutrophilic dermatosis characterized by acute fever, neutrophilia, painful erythematous and edematous papules, plaques, or nodules of the skin (Fig. 3). It is a rare extraintestinal manifestation of IBD [120]. It has also been associated with other conditions such as infections (upper respiratory and gastrointestinal) [121], pregnancy [122], malignancy (hematologic or solid tumors) [123], and drugs (most common—granulocyte-colony stimulating factor) [124]. High erythrocyte sedimentation rate (ESR) [125], low hemoglobin levels [125], and vesiculobullous lesions [126] could



Fig. 3 Sweet syndrome. Image reproduced with permission from Galen Foulke, MD, Department of Dermatology, Penn State Milton S. Hershey Medical Center, Hershey, PA, USA

be markers of underlying malignancy in Sweet syndrome and may need further work up in these patients.

The exact pathogenesis of Sweet syndrome is not well understood. Several interleukins such as IL-1, IL-3, IL-6, and IL-8 have been postulated to contribute to the pathogenesis of Sweet syndrome. Th1 cytokines (IL-2, IFN-gamma) rather than Th2 cytokines (IL-) may play a role in the pathogenesis of Sweet syndrome [127]. Other possible factors in the pathogenesis of Sweet syndrome include hypersensitivity reactions from microbial antigens leading to neutrophil activation and infiltration by cytokines [128] and genetic susceptibility (chromosome 3q abnormalities and HLA-B54, MEFV gene mutations) [129–131].

Corticosteroids are the first-line treatment for Sweet syndrome**.** Topical and intralesional corticosteroids may be used as an adjunct to systemic corticosteroids in widespread lesions [132]. A retrospective study of 90 patients with Sweet syndrome showed that colchicine was an effective drug and can help reduce corticosteroid usage in the treatment of Sweet syndrome [126]. Less frequently used drugs include dapsone and potassium iodide. Few case reports suggest the utility of rituximab in the treatment of refractory Sweet syndrome [133, 134]. Agarwal A et al. reported a case of successful treatment of refractory subcutaneous Sweet syndrome with adalimumab [135].

Granulomatous Cheilitis

Granulomatous cheilitis (GC) is characterized by chronic swelling of one or both lips due to granulomatous inflammation, first described by Miescher in 1945. It is considered to be an incomplete variant of Melkersson-Rosenthal Syndrome (MRS), which is a triad of recurrent orofacial edema, recurrent facial nerve palsy, and fissuring of the tongue [136]. The exact mechanism of GC is unknown. Proposed mechanisms include allergic reactions, autoimmune causes, chronic dental infections, and an association with CD. Skin prick tests are often positive in almost half of these patients. Several case reports of GC associated with the CD are reported in the medical literature [137, 138].

Although definite treatment is not available, treatment options include avoidance of the allergen [139] and antibiotics [140] with or without intralesional corticosteroids [141] . Treatment of underlying psychiatric comorbidity often helps to decrease relapses [142].

Therapies in IBD

Anti-tumor Necrosis Factor Alpha Therapy

Anti-tumor necrosis factor-alpha (anti-TNF-α) drugs—infliximab, adalimumab, golimumab, and certolizumab pegol—are Food and Drug Administration (FDA) approved for the treatment of IBD in the USA [143]. These drugs are commonly used for the induction and maintenance of remission in patients including but not limited to those with moderate to severe CD and/or those who do not respond to a course of steroid therapy or unable to wean off the steroids. Significant side effects related to anti-TNF-α drugs include serious infections, malignancy, worsening of heart failure, dermatological manifestations (such as psoriasis), and infusion-related reactions.

Serious infections include reactivation of latent tuberculosis (TB), invasive fungal infections, bacterial, viral infections, and other opportunistic pathogens, including Legionella and Listeria [144]. Reactivation of hepatitis B can occur in patients who were exposed to the infection in the past. Patients should always be tested for latent TB and hepatitis B immune status prior to initiating biologic therapy. Serious infections are more likely to occur if patients are on concomitant immunosuppressant, such as methotrexate, azathioprine, or corticosteroids. The risk appears to be highest in patients with concomitant steroid therapy.

Malignancies such as lymphoma, particularly a rare type of T cell lymphoma—hepatosplenic T cell lymphoma, have been reported with anti-TNF-α drug in children and younger adults [145–147]. Reactivation of melanoma has also been reported in patients on anti-TNF-α drug [148]. Other potential side effects of anti-TNF-α drug include detection of anti-nuclear antibody titers after initiation of the therapy, and rare cases of lupus-like syndrome have also been reported [149]. New diagnosis or worsening of underlying demyelinating disorders (such as multiple sclerosis, optic neuritis) has also been reported with anti-TNF-α drugs [150]. These drugs can also worsen underlying heart failure.

Although anti-TNF-α drugs are effective in the treatment of psoriasis, they can paradoxically cause psoriasis as a side effect. It is usually more common in women and often localized to palms, soles, and scalp, a phenomenon that has been described

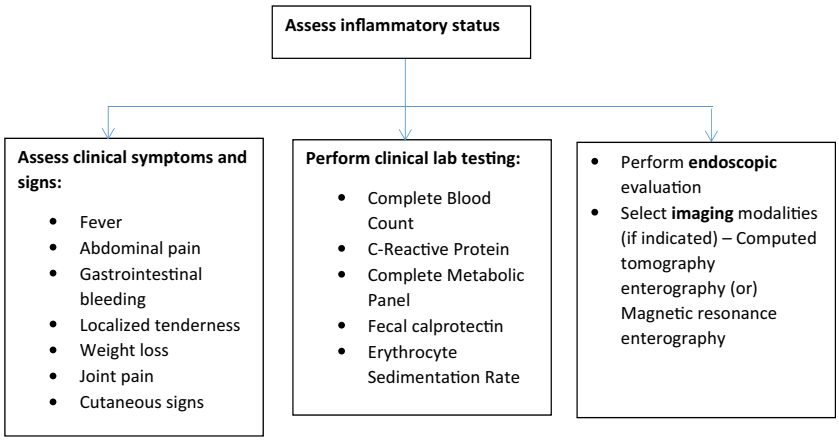


Fig. 4 Algorithm for diagnosis of CD and UC. Modified based on the American Gastroenterological Association (AGA) recommendations

as inverse psoriasis [151]. A recent nationwide cohort study of 7415 IBD patients in Spain showed an incidence of psoriasis of 0.5% per patient year with anti-TNF-α drugs [152].

Infliximab is chimeric IgG1 monoclonal antibody and is highly specific against tumor necrosis factor-alpha, which is a major mediator of gastrointestinal inflammation in IBD. It is administered at a dose of 5 mg/kg infusion at 0, 2, and 6 weeks and then every 4–8 weeks for IBD patients. The dose may be increased to 10 mg/kg, if needed, based on the clinical response.

There are adverse reactions associated with infliximab and may need to stop the medication in patients who develop severe reactions. Premedication with anti-histamine, acetaminophen, and/or corticosteroids should be considered to prevent mild infusion related reactions such as flushing, mild rash, fever, or mild wheezing. Other common side effects associated with infliximab include head ache (18%), upper respiratory infections (flu-like illness), and opportunistic infections.

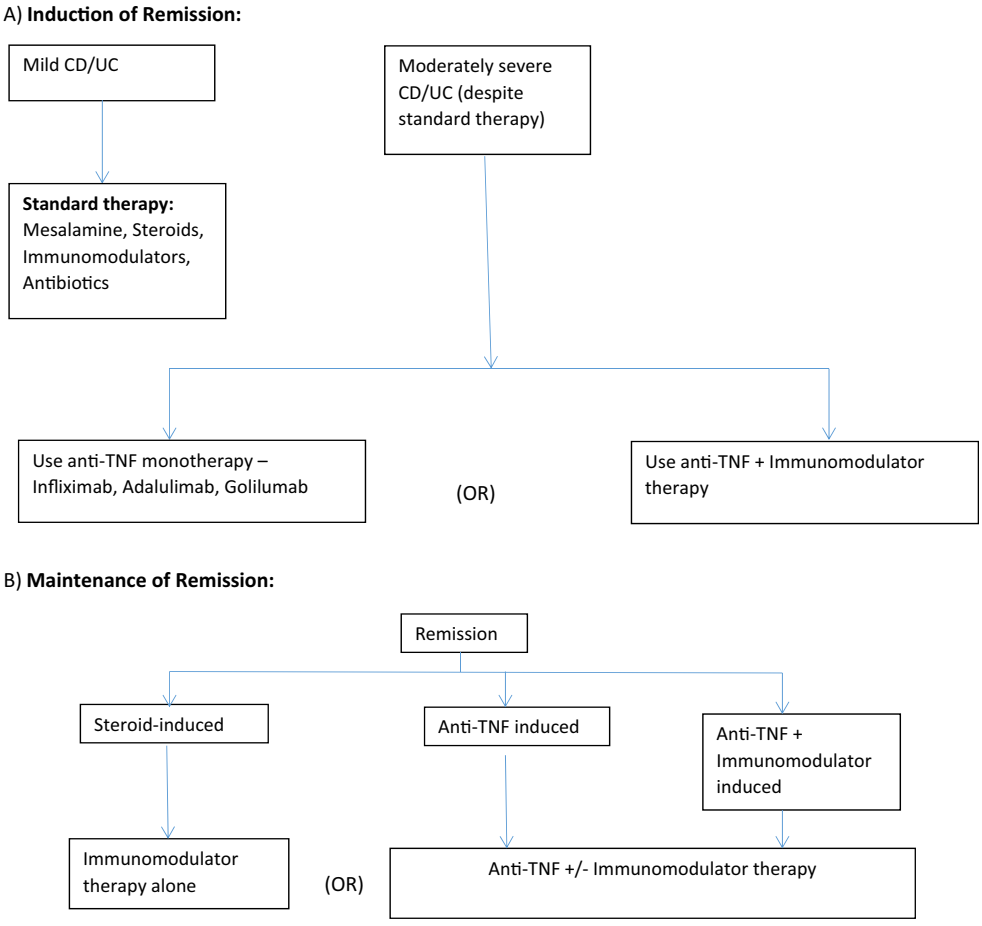


Fig. 5 Algorithm for the medical management of CD and UC. Modified based on the American Gastroenterological Association (AGA) guidelines—Jonathan P. Terdiman, Claudia B. Gruss, Joel J. Heidelbaugh, Shahnaz Sultan, Yngve T. Falck–Ytter the AGA Institute Clinical Practice and Quality Management Committee Published Online: March 04, 2014

A single-center retrospective study of 336 IBD patients treated with infliximab showed that 8.9% of the patients developed systemic adverse reaction to infliximab and 50% of them who developed the adverse reaction had to discontinue the medication [153]. More recently, there is data on infliximab desensitization which can be safely performed by gradually increasing doses starting at a dilution of 0.1 mg/mL to reach the full treatment dose over approximately 4 to 6 h [153]. This allows patients who are responding to the medication to continue after an initial reaction to infusion.

Adalimumab is a recombinant monoclonal antibody that binds to human tumor necrosis factor alpha and in turn decreases the gut inflammation. It is administered at a dose of 40 mg subcutaneously every 2 weeks for maintenance of IBD. It has the same side effect profile as the infliximab.

Certolizumab pegol is another anti-TNF-α drug that is FDA approved for the treatment of CD. It is a pegylated humanized Fab' fragment of the tumor necrosis factor alpha monoclonal antibody [154]. It is not a complete antibody as it lacks the Fc region. It is administered at a dose of 400 mg subcutaneously every 4 weeks for maintenance. The pegylated molecule may have a unique advantage in pregnancy as it does not cross the placental barrier in any significant way [155].

Other medications used in the treatment of IBD include immunomodulators (azathioprine, 6-mercaptopurine), vedolizumab, and ustekinumab. Algorithms for the approach to diagnosis and management of CD and UC are shown in Figs. 4 and 5.

Conclusion

IBD is a complex, chronic, immune-mediated condition primarily of the gastrointestinal tract. Our understanding of the immunology and pathophysiology is evolving, and with that are opportunities to further explore other therapeutic pathways.

There are several immune-mediated conditions associated with IBD. These manifest either as extraluminal manifestations of IBD or as separate disease entities. The clinical course of the extraluminal manifestations of IBD does not always mirror the clinical activity of the bowel disease. This is a further indication that the clinical pathways of the two conditions are not always driven by the same immunological or pathophysiological mechanism.

Some associated conditions including inverse psoriasis are manifested after treatment, typically with anti-TNF alpha drugs. Further studies are needed to better understand the predisposing factors in subgroups of these IBD patients.

The past few years have seen significant advances in the treatment of IBD. In addition to traditional medications including 5'ASA, thiopurines, steroids, and anti-metabolites, several biologic agents have come to market. Although this provides broader therapeutic choices, not all patients respond similarly to these drugs and those who do so may lose response over time. Explanations for this observation include the complexity of the innate and adaptive immune systems and our realization that pathways of inflammation are varied in various clinical phenotypes of IBD. Recent treatment strategies include dual/combination treatment to help improve durability of response by reducing antibody formation and perhaps by attacking the disease by different pathways. Side effects of the treatment and the significant cost burden remain a challenge for these patients.

IBD patients especially patients with CD are at increased risk of nutritional deficiencies. This may be due to decreased nutrient intake associated with sitophobia, increased losses, and/or decreased absorption. Micronutrient deficiencies noted in IBD include vitamins and several minerals including iron, zinc, selenium, and calcium deficiencies. Simple interventions including replacement of vitamins have been shown to reduce associated co-morbidities in IBD. There is conflicting data on the potential benefits of enteral nutrition on disease course, especially in children. There is a window of opportunity to further investigate the effects of the nutritional adjustments on the intestinal microbiome.

Over the next several years, our understanding of the immunological basis of IBD will continue to develop. It is our expectation that this will lead to a better understanding of potential safer therapeutic targets with better outcomes. In addition, there is an opportunity to explore therapies that may target other associated conditions and perhaps get us closer to a cure.

Compliance with Ethical Standards

Conflict of Interest There are no conflicts of interest relevant to this manuscript. However, for full disclosure, Dr. Clarke is on the speakers' bureau for AbbVie, Takeda, and Janssen. In addition, he has served on an Ad Board for Pfizer.

Ethical Approval and Informed Consent This is a review article; no patients were involved, and informed consent was not required. Permission was obtained for all images used and appropriate attribution/acknowledgement stated.

Disclosures Speakers Bureau for Abbvie, Janssen and Takeda; Ad Board for Pfizer.

References

1. Baumgart DC, Carding SR (2007) Inflammatory bowel disease: cause and immunobiology. Lancet 369:1627–1640
2. Molodecky NA, Soon IS, Rabi DM, Ghali WA, Ferris M, Chernoff G, Benchimol EI, Panaccione R, Ghosh S, Barkema HW, Kaplan GG (2012) Increasing incidence and prevalence of the inflammatory bowel diseases with time, based on systematic review. Gastroenterology 142:46–54

3. Anderson CA, Massey DC, Barrett JC et al (2009) Investigation of Crohn's disease risk loci in ulcerative colitis further defines their molecular relationship. Gastroenterology 136:523–529
4. Franke A, McGovern DP, Barrett JC et al (2010) Genome-wide meta-analysis increases to 71 the number of confirmed Crohn's disease susceptibility loci. Nat Genet 42:1118–1125
5. Fukata M, Abreu MT (2009) Pathogen recognition receptors, cancer and inflammation in the gut. Curr Opin Pharmacol 9:680–687
6. Lakatos PL (2009) Environmental factors affecting inflammatory bowel disease: have we made progress? Dig Dis 27:215–225
7. de Lange KM, Moutsianas L, Lee JC et al (2017) Genome-wide association study implicates immune activation of multiple integrin genes in inflammatory bowel disease. Nat Genet 49: 256–261
8. Molodecky NA et al (2012) Increasing incidence and prevalence of the inflammatory bowel diseases with time, based on systematic review. Gastroenterology 142:46–54. e42
9. Kaplan GG et al (2015) The global burden of IBD: from 2015 to 2025. Nat Rev Gastroenterol Hepatol 12:720–727
10. Shivashankar R, Tremaine WJ, Harmsen WS, Loftus EV Jr (2017) Incidence and prevalence of Crohn's disease and ulcerative colitis in Olmsted County, Minnesota from 1970 through 2010. Clin Gastroenterol Hepatol 15(6):857–863
11. Nerich V et al (2006) Geographical variations of inflammatory bowel disease in France: a study based on national health insurance data. Inflamm Bowel Dis 12:218–226
12. Freeman HJ (2007) Application of the Montreal classification for Crohn's disease to a single clinician database of 1015 patients. Can J Gastroenterol 21:363–366
13. Farmer RG, Hawk WA, Turnbull RB Jr (1975) Clinical patterns in Crohn's disease: a statistical study of 615 cases. Gastroenterology 68(4 Pt 1):627
14. Pimentel M, Chang M, Chow EJ, Tabibzadeh S, Kirit-Kiriak V, Targan SR, Lin HC (2000) Identification of a prodromal period in Crohn's disease but not ulcerative colitis. Am J Gastroenterol 95(12):3458
15. Mekhjian HS, Switz DM, Melnyk CS, Rankin GB, Brooks RK (1979) Clinical features and natural history of Crohn's disease. Gastroenterology. 77(4 Pt 2):898
16. Thoreson R, Cullen JJ (2007 Jun.) Pathophysiology of inflammatory bowel disease: an overview. Surg Clin North Am 87(3):575–585
17. A. M. C. Faria, D. Mucida, D.-M. McCafferty, N. M. Tsuji, and V. Verhasselt (2012) "Tolerance and inflammation at the gut mucosa, " *Clinical and Developmental Immunology*, vol. 2012, Article ID 738475, pages, 3
18. van der Flier LG, Clevers H (2009) Stem cells, self-renewal, and differentiation in the intestinal epithelium. Annu Rev Physiol 71: 241–260
19. Geremia A, Biancheri P, Allan P, Corazza GR, Di SA (2014) Innate and adaptive immunity in inflammatory bowel disease. Autoimmun Rev 13:3–10
20. Geremia A, Biancheri P, Allan P et al (2014) Innate and adaptive immunity in inflammatory bowel disease. Autoimmun Rev 13(1): 3–10
21. Kaser A, Blumberg RS (2010) Endoplasmic reticulum stress and intestinal inflammation. Mucosal Immunol 3:11–16
22. Salim SY, Soderholm JD (2011) Importance of disrupted intestinal barrier in inflammatory bowel diseases. Inflamm Bowel Dis 17: 362–381
23. Turner JR (2006) Molecular basis of epithelial barrier regulation: from basic mechanisms to clinical application. Am J Pathol 169(6):1901–1909
24. Salzman NH, Hung K, Haribhai D, Chu H, Karlsson-Sjöberg J, Amir E, Teggatz P, Barman M, Hayward M, Eastwood D, Stoel M, Zhou Y, Sodergren E, Weinstock GM, Bevins CL, Williams CB, Bos NA (2010) Enteric defensins are essential regulators of intestinal microbial ecology. Nat Immunol 11(1):76
25. Hermiston ML, Gordon JI (1995) Inflammatory bowel disease and adenomas in mice expressing a dominant negative N-cadherin. Science. 270(5239):1203
26. Barrett JC, Lee JC, Lees CW et al (2009) Genome-wide association study of ulcerative colitis identifies three new susceptibility loci, including the HNF4A region. Nat Genet 41:1330–1334
27. Anderson CA, Boucher G, Lees CW et al (2011) Meta-analysis identifies 29 additional ulcerative colitis risk loci, increasing the number of confirmed associations to 47. Nat Genet 43:246–252
28. Uehara A, Fujimoto Y, Fukase K, Takada H (2007) Various human epithelial cells express functional Toll-like receptors, NOD1 and NOD2 to produce anti-microbial peptides, but not proinflammatory cytokines. Mol Immunol 44:3100–3111
29. Wehkamp J, Harder J, Weichenthal M et al (2003) Inducible and constitutive betadefensins are differentially expressed in Crohn's disease and ulcerative colitis. Inflamm Bowel Dis 9:215–223
30. Ogura Y, Bonen DK, Inohara N, Nicolae DL, Chen FF, Ramos R, Britton H, Moran T, Karaliuskas R, Duerr RH, Achkar JP, Brant SR, Bayless TM, Kirschner BS, Hanauer SB, Nuñez G, Cho JH (2001) A frameshift mutation in NOD2 associated with susceptibility to Crohn's disease. Nature 411(6837):603
31. Hugot JP, Chamaillard M, Zouali H, Lesage S, Cézard JP, Belaiche J, Almer S, Tysk C, O'Morain CA, Gassull M, Binder V, Finkel Y, Cortot A, Modigliani R, Laurent-Puig P, Gower-Rousseau C, Macry J, Colombel JF, Sahbatou M, Thomas G (2001) Association of NOD2 leucine-rich repeat variants with susceptibility to Crohn's disease. Nature 411(6837):599
32. Glick D, Barth S, Macleaod KF (2010) Autophagy: cellular and molecular mechanisms. J Pathol 221(1):3–12
33. Deretic V, Saitoh T, Akira S (2013) Autophagy in infection, inflammation and immunity. Nat Rev Immunol 13(10):722–737
34. Hampe J, Franke A, Rosenstiel P et al (2007) A genome-wide association scan of nonsynonymous SNPs identifies a susceptibility variant for Crohn disease in ATG16L1. Nat Genet 3(9):207–211
35. Parkes M, Barrett JC, Prescott NJ et al (2007) Sequence variants in the autophagy gene IRGM and multiple other replicating loci contribute to Crohn's disease susceptibility. Nat Genet 39:830–832
36. Reinecker HC, Steffen M, Witthoeft T, Pflueger I, Schreiber S, MacDermott RP, Raedler A (1993) Enhanced secretion of tumour necrosis factor-alpha, IL-6, and IL-1 beta by isolated lamina propria mononuclear cells from patients with ulcerative colitis and Crohn's disease. Clin Exp Immunol 94(1):174
37. Reimund JM, Wittersheim C, Dumont S, Muller CD, Kenney JS, Baumann R, Poindron P, Duclos B (1996) Increased production of tumour necrosis factor-alpha interleukin-1 beta, and interleukin-6 by morphologically normal intestinal biopsies from patients with Crohn's disease. Gut 39(5):684–689
38. Kamada N, Hisamatsu T, Okamoto S, Chinen H, Kobayashi T, Sato T, Sakuraba A, Kitazume MT, Sugita A, Koganei K, Akagawa KS, Hibi T (2008) Unique CD14 intestinal macrophages contribute to the pathogenesis of Crohn disease via IL-23/IFN-gamma axis. J Clin Invest 118(6):2269–2280
39. Romagnani S (1994) Lymphokine production by human T cells in disease states. Annu Rev Immunol 12:227–257
40. Korn T, Bettelli E, Oukka M, Kuchroo VK (2009) IL-17 and Th17 cells. Annu Rev Immunol 27:485–517
41. Flammer JR, Rogatsky I (2011) Minireview: glucocorticoids in autoimmunity: unexpected targets and mechanisms. Mol Endocrinol 25:1075–1086
42. Kühn R, Löhler J, Rennick D, Rajewsky K, Müller W (1993) Interleukin-10-deficient mice develop chronic enterocolitis. Cell 75(2):263

43. Fuss IJ, Marth T, Neurath MF, Pearlstein GR, Jain A, Strober W (1999) Anti-interleukin 12 treatment regulates apoptosis of Th1 T cells in experimental colitis in mice. Gastroenterology 117(5): 1078
44. Powrie F, Leach MW, Mauze S, Menon S, Caddle LB, Coffman RL (1994) Inhibition of Th1 responses prevents inflammatory bowel disease in scid mice reconstituted with CD45RBhi CD4+ T cells. Immunity 1(7):553
45. Targan SR, Hanauer SB, van Deventer SJ, Mayer L, Present DH, Braakman T, DeWoody KL, Schaible TF, Rutgeerts PJ, Crohn's Disease cA2 Study Group (1997) A short-term study of chimeric monoclonal antibody cA2 to tumor necrosis factor alpha for Crohn's disease. N Engl J Med 337(15):1029
46. Podolsky DK (2002) Inflammatory bowel disease. N Engl J Med 347:417–429
47. Monteleone G, Trapasso F, Parrello T et al (1999) Bioactive IL-18 expression is up-regulated in Crohn's disease. J Immunol 163: 143–147
48. Zhou L, Ivanov II, Spolski R et al (2007) IL-6 programs T(H)-17 cell differentiation by promoting sequential engagement of the IL-21 and IL-23 pathways. Nat Immunol 8:967–974
49. Monteleone G, Monteleone I, Fina D et al (2005) Interleukin-21 enhances T-helper cell type I signaling and interferon-gamma production in Crohn's disease. Gastroenterology 128:687–694
50. Sarra M, Monteleone I, Stolfi C et al (2010) Interferon-gamma-expressing cells are a major source of interleukin-21 in inflammatory bowel diseases. Inflamm Bowel Dis 16:1332–1339
51. Dore J, Corthier G (2010) The human intestinal microbiota. Gastroenterol Clin Biol 34(Suppl. 1):S7–S15
52. Lozupone CA, Stombaugh JI, Gordon JI, Jansson JK, Knight R (2012) Diversity, stability and resilience of the human gut microbiota. Nature 489(7415):220–230
53. Hildebrandt MA, Hoffmann C, Sherrill-Mix SA, Keilbaugh SA, Hamady M, Chen YY, Knight R, Ahima RS, Bushman F, Wu GD (2009) High-fat diet determines the composition of the murine gut microbiome independently of obesity. Gastroenterology 137(5): 1716–1724 e1–2
54. Weinstock JV (2006) Helminths and mucosal immune modulation. Ann N Y Acad Sci 1072:356–364
55. Margolis DJ, Fanelli M, Hoffstad O, Lewis JD (2010) Potential association between the oral tetracycline class of antimicrobials used to treat acne and inflammatory bowel disease. Am J Gastroenterol 105(12):2610
56. Elson CO, Cong Y, McCracken VJ, Dimmitt RA, Lorenz RG, Weaver CT (2005) Experimental models of inflammatory bowel disease reveal innate, adaptive, and regulatory mechanisms of host dialogue with the microbiota. Immunol Rev 206:260–276
57. Garrett WS, Lord GM, Punit S, Lugo-Villarino G, Mazmanian SK, Ito S, Glickman JN, Glimcher LH (2007) Communicable ulcerative colitis induced by T-bet deficiency in the innate immune system. Cell 131(1):33–45
58. Frank DN, St Amand AL, Feldman RA, Boedeker EC, Harpaz N, Pace NR (2007) Molecular-phylogenetic characterization of microbial community imbalances in human inflammatory bowel diseases. Proc Natl Acad Sci U S A 104(34):13780–13785
59. Manichanh C, Rigottier-Gois L, Bonnaud E, Gloux K, Pelletier E, Frangeul L, Nalin R, Jarrin C, Chardon P, Marteau P, Roca J, Dore J (2006) Reduced diversity of faecal microbiota in Crohn's disease revealed by a metagenomic approach. Gut 55(2):205–211
60. Hansen R, Russell RK, Reiff C et al (2012) Microbiota of de-novo pediatric IBD: increased Faecalibacterium prausnitzii and reduced bacterial diversity in Crohn's but not in ulcerative colitis. Am J Gastroenterol 107:1913–1922
61. Morgan XC, Tickle TL, Sokol H et al (2012) Dysfunction of the intestinal microbiome in inflammatory bowel disease and treatment. Genome Biol 13:R79
62. Moustafa A, Li W, Anderson EL, Wong EHM, Dulai PS, Sandborn WJ et al (2018) Genetic risk, dysbiosis, and treatment stratification using host genome and gut microbiome in inflammatory bowel disease. Clin Transl Gastroenterol 18:9(1)
63. Marteau P (2009) Bacterial flora in inflammatory bowel disease. Dig Dis 27(Suppl. 1):99–103
64. Reshef L, Kovacs A, Ofer A, Yahav L, Maharshak N, Keren N, Konikoff FM, Tulchinsky H, Gophna U, Dotan I (2015) Pouch inflammation is associated with a decrease in specific bacterial taxa. Gastroenterology 149(3):718–727
65. Morgan XC, Kabakchiev B, Waldron L, Tyler AD, Tickle TL, Milgrom R, Stempak JM, Gevers D, Xavier RJ, Silverberg MS, Huttenhower C (2015) Associations between host gene expression, the mucosal microbiome, and clinical outcome in the pelvic pouch of patients with inflammatory bowel disease. Genome Biol 16:67
66. Zachos M, Tondeur M, Griffiths AM (2007) Enteral nutritional therapy for induction of remission in Crohn's disease. Cochrane Database Syst Rev 1:CD000542
67. Brestoff JR, Artis D (2013) Commensal bacteria at the interface of host metabolism and the immune system. Nat Immunol 14:676–684
68. Han PD, Burke A, Baldassano RN, Rombeau JL, Lichtenstein GR (1999) Nutrition and inflammatory bowel disease. Gastroenterol Clin N Am 28(2):423e43
69. Klement E, Cohen RV, Boxman J, Joseph A, Reif S (2004) Breastfeeding and risk of inflammatory bowel disease: a systematic review with meta-analysis. Am J Clin Nutr 80:1342–1352
70. Zachos M, Tondeur M, Griffiths AM (2001) Enteral nutritional therapy for inducing remission of Crohn's disease. Cochrane Database Syst Rev 3:CD000542
71. Racine A, Carbonnel F, Chan SS, Hart AR et al (2016) Dietary patterns and risk of inflammatory bowel disease in Europe: results from the EPIC study. Inflamm Bowel Dis 22(2):345–354
72. Chan SSM, Luben R, Olsen A, Tjonneland A, Kaaks R, Lindgren S et al (2014) Association between high dietary intake of the n-3 polyunsaturated fatty acid docosahexaenoic acid and reduced risk of Crohn's disease. Aliment Pharmacol Ther 39:834e42
73. Jantchou P, Morois S, Clavel-Chapelon F et al (2010) Animal protein intake and risk of inflammatory bowel disease: the E3N prospective study. Am J Gastroenterol 105:2195–2201
74. Ananthakrishnan AN, Khalili H, Konijeti GG, Higuchi LM, de Silva P, Fuchs CS et al (2014) Long-term intake of dietary fat and risk of ulcerative colitis and Crohn's disease. Gut 6:776e84
75. Vagianos K, Bector S, McConnell J, Bernstein CN (2007) Nutrition assessment of patients with inflammatory bowel disease. JPEN J Parenter Enteral Nutr 31(4):311
76. Phelip JM, Ducros V, Faucheron JL, Flourie B, Roblin X (2008) Association of hyperhomocysteinemia and folate deficiency with colon tumors in patients with inflammatory bowel disease. Inflamm Bowel Dis 14(2):242
77. Del Pinto R, Peitrapaoli D, Chadar AK et al (2015) Association between inflammatory bowel disease and vitamin D deficiency: a systematic review and meta-analysis. Inflamm Bowel Dis 21(11): 2708–2717
78. White JH (2008) Vitamin D signaling, infectious diseases, and regulation of innate immunity. Infect Immun 76(9):3837–3843
79. Baeke F, van Etten E, Gysemans C, Overbergh L, Mathieu C (2008) Vitamin D signaling in immune-mediated disorders: evolving insights and therapeutic opportunities. Mol Asp Med 29(6): 376–387
80. Ardesia M, Ferlazzo G, Fries W. Vitamin D and inflammatory bowel disease. Biomed Res In. 2015
81. Garg M, Rosella O, Lubel JS, Gibson PR (2013) Association of circulating vitamin D concentrations with intestinal but not

systemic inflammation in inflammatory bowel disease. Inflamm Bowel Dis 19(12):2634–2643
82. Kabbani TA, Koutroubakis IE et al. Association of vitamin D level with clinical status in inflammatory bowel disease: a 5-year longitudinal study
83. Prasad AS (2000) Effects of zinc deficiency on Th1 and Th2 cytokine shifts. J Infect Dis 182(Suppl 1):S62–S68
84. Ojuawo A, Keith L (2002) The serum concentrations of zinc, copper and selenium in children with inflammatory bowel disease. Cent Afr J Med 48:116–119
85. Alkhouri RH, Hashmi H, Baker RD et al (2013) Vitamin and mineral status in patients with inflammatory bowel disease. J Pediatr Gastroenterol Nutr 56:89–92
86. Siva S, Rubin DT, Gulotta G, Wroblewski K, Pekow J (2017) Zinc deficiency is associated with poor clinical outcomes in patients with inflammatory bowel disease. Inflamm Bowel Dis 23(1): 152–157
87. Ananthakrishnan AN, Khalili H, Song M, Higuchi LM, Richter JM, Chan AT (2015) Zinc intake and risk of Crohn's disease and ulcerative colitis: a prospective cohort study. Int J Epidemiol 44: 1995–2005
88. Dziechciarz P, Horvath A, Shamir R, Szajewska H (2007) Meta-analysis: enteral nutrition in active Crohn's disease in children. Aliment Pharmacol Ther 26(6):795–806
89. Akobeng AK, Thomas AG (2007) Enteral nutrition for maintenance of remission in Crohn's disease. Cochrane Database Syst Rev 3:CD005984
90. Nakahigashi M, Yamamoto T, Sacco R, Hanai H, Kobayashi F (2016) Enteral nutrition for maintaining remission in patients with quiescent Crohn's disease: current status and future perspectives. Int J Color Dis 31:1–7
91. Travis SP, Stange EF, Lémann M, Oresland T, Chowers Y, Forbes A et al (2006) European evidence based consensus on the diagnosis and management of Crohn's disease: current management. Gut 55(Suppl 1):i16–i35
92. Konno M, Takahashi M, Toita N, Fujiwara S, Nojima M (2015) Long-term therapeutic effectiveness of maintenance enteral nutrition for Crohn's disease. Pediatr Int 57(2):276–280
93. Frivolt K, Schwerd T, Werkstetter KJ, Schwarzer A, Schatz SB, Bufler P, Koletzko S (2014) Repeated exclusive enteral nutrition in the treatment of paediatric Crohn's disease: predictors of efficacy and outcome. Aliment Pharmacol Ther 39(12):1398–1407
94. Wall CL, Day AS, Gearry RB (2013) Use of exclusive enteral nutrition in adults with Crohn's disease: a review. World J Gastroenterol 19(43):7652–7660
95. Yang Q, Gao X, Chen H, Li M, Wu X, Zhi M, Lan P, Hu P (2017) Efficacy of exclusive enteral nutrition in complicated Crohn's disease. Scand J Gastroenterol 52(9):995–1001
96. Bernstein CN, Blanchard JF, Rawsthorne P, Yu N (2001) The prevalence of extraintestinal diseases in inflammatory bowel disease: a population-based study. Am J Gastroenterol 96(4):1116
97. Das KM, Vecchi M, Sakamaki S (1990) A shared and unique epitope(s) on human colon, skin, and biliary epithelium detected by a monoclonal antibody. Gastroenterology 98(2):464
98. Orchard TR, Chua CN, Ahmad T, Cheng H, Welsh KI, Jewell DP (2002) Uveitis and erythema nodosum in inflammatory bowel disease: clinical features and the role of HLA genes. Gastroenterology 123(3):714
99. Ruocco E, Sangiuliano S, Gravina AG, Miranda A, Nicoletti G (2009) Pyoderma gangrenosum: an updated review. J Eur Acad Dermatol Venereol 23(9):1008–1017
100. Sasor SE, Soleimani T, Chu MW, Cook JA, Nicksic PJ, Tholpady SS (2018) Pyoderma gangrenosum demographics, treatments, and outcomes: an analysis of 2,273 cases. J Wound Care 27(Sup1):S4–S8
101. Powell FC, Hackett BC, Wallach D. Pyoderma gangrenosum. In: Fitzpatrick's dermatology in general medicine, 8th ed, Goldsmith LA, Katz SI, Gilchrest BA, et al (Eds), McGraw-Hill Companies, Inc., New York 2012. Vol 1, p.371
102. Wise CA, Gillum JD, Seidman CE, Lindor NM, Veile R, Bashiardes S, Lovett M (2002) Mutations in CD2BP1 disrupt binding to PTP PEST and are responsible for PAPA syndrome, an autoinflammatory disorder. Hum Mol Genet 11(8):961
103. Marzano AV, Trevisan V, Gattorno M, Ceccherini I, De Simone C, Crosti C (2013) Pyogenic arthritis, pyoderma gangrenosum, acne, and hidradenitis suppurativa (PAPASH): a new autoinflammatory syndrome associated with a novel mutation of the PSTPIP1 gene. JAMA Dermatol 149(6):762
104. Binus AM, Qureshi AA, Li VW, Winterfield LS (2011) Pyoderma gangrenosum: a retrospective review of patient characteristics, comorbidities and therapy in 103 patients. Br J Dermatol 165(6): 1244
105. Xia FD, Liu K, Lockwood S, Butler D, Tsiaras WG, Joyce C, Mostaghimi A (2018) Risk of developing pyoderma gangrenosum after procedures in patients with a known history of pyoderma gangrenosum—a retrospective analysis. J Am Acad Dermatol 78(2):310–314 e1
106. Jockenhöfer F, Wollina U, Salva KA, Benson S, Dissemond J. The PARACELSUS score: a novel diagnostic tool for pyoderma gangrenosum. Br J Dermatol 2018. doi: https://doi.org/10.1111/bjd.16401
107. Leiphart PA, Lam CC, Foulke GT (2017) Suppression of pathergy in pyoderma gangrenosum with infliximab allowing for successful tendon debridement. JAAD Case Rep. 4(1):98–100
108. Le Cleach L, Moguelet P, Perrin P, Chosidow O (2011) Is topical monotherapy effective for localized pyoderma gangrenosum? Arch Dermatol 147(1):101–103
109. Reichrath J, Bens G, Bonowitz A, Tilgen W (2005) Treatment recommendations for pyoderma gangrenosum: an evidence-based review of the literature based on more than 350 patients. J Am Acad Dermatol 53(2):273–283
110. Brooklyn TN, Dunnill MG, Shetty A, Bowden JJ, Williams JD, Griffiths CE, Forbes A, Greenwood R, Probert CS (2006) Infliximab for the treatment of pyoderma gangrenosum: a randomised, double blind, placebo controlled trial. Gut 55(4):505
111. Song H, Lahood N, Mostaghimi A (2017) Intravenous immunoglobulin as adjunct therapy for refractory pyoderma gangrenosum: systematic review of cases and case series. Br J Dermatol. 5
112. Van Hale HM, Rogers RS, Zone JJ, Philip R, Greipp R (1985) Pyostomatitis vegetans—a reactive mucosal marker for inflammatory disease of the gut. Arch Dermatol 121:94–98
113. Clark LG, Tolkachjov SN, Bridges AG, Camilleri MJ (2016) Pyostomatitis vegetans (PSV)-pyodermatitis vegetans (PDV): a clinicopathologic study of 7 cases at a tertiary referral center. J Am Acad Dermatol 75(3):578–584
114. NIgen S, Poulin Y, Rochette L, Levesque MH, Gagne E (2003) Pyodermatitis-pyostomatitis vegetans: two cases and a review of the literature. J Cutan Med Surg 7(3):250–255
115. Hegarty AM, Barett AW, Scully C (2004) Pyostomatitis vegetans. Clin Exp Dermatol 29(1):1–7
116. Thornhill MH, Zakrzewska JM, Gilkes JJH (1992) Pyostomatitis vegetans: report of three cases and review of the literature. J Oral Pathol Med 21:128–133
117. Soriano ML, Martinez N, Grilli R, Farina MC, Martin L, Requena L (1999) Pyodermatitis-pyostomatitis vegetans. Report of a case and review of the literature. Oral Surg Oral Med Oral Pathol Oral Radiol Endod 87:322–326
118. Storwick GS, Prihoda MB, Fulton RJ, Wood WS (1994) Pyodermatitis-pyostomatitis vegetans: a specific marker for inflammatory bowel disease. J Am Acad Dermatol 31:336–341

119. Ballo FS, Camisa C, Allen CM (1989) Pyostomatitis vegetans: report of a case and review of the literature. J Am Acad Dermatol 21:381–387
120. Lopes Caçola R, Soares M, Cardoso C, Furtado A (2016) Sweet's syndrome complicating ulcerative colitis: a rare association. BMJ Case Rep 20:2016
121. Cohen PR, Hongsmann H, Kurzrock R (2012) Acute febrile neutrophilic dermatosis (Sweet syndrome). In: Fitzpatrick's dermatology in general medicine, 8th ed, Goldsmith LA, Katz SI, Gilchrest BA, et al. (Eds), McGraw Hill, Vol 1, p.362
122. Yang CS, Teeple M, Muglia J, Robinson-Bostom L (2016) Inflammatory and glandular skin disease in pregnancy. Clin Dermatol 34(3):335–343
123. Cohen PR, Kurzrock R (1993) Sweet's syndrome and cancer. Clin Dermatol 11(1):149–157
124. Rochet NM, Chavan RN, Cappel MA, Wada DA, Gibson LE (2013) Sweet syndrome: clinical presentation, associations, and response to treatment in 77 patients. J Am Acad Dermatol 69(4): 557
125. Casarin Costa JR, Virgens AR, de Oliveira ML, Dias NF, Samorano LP, Valente NYS, Festa NC (2017) Sweet syndrome: clinical features, histopathology, and associations of 83 cases. J Cutan Med Surg 21(3):211–216
126. Amouri M, Masmoudi A, Ammar M, Boudaya S, Khabir A, Boudawara T, Turki H (2016) Sweet's syndrome: a retrospective study of 90 cases from a tertiary care center. Int J Dermatol 55(9): 1033–1039
127. Giasuddin AS, El-Orfi AH, Ziu MM, El-Barnawi NY (1998) Sweet's syndrome: is the pathogenesis mediated by helper T cell type 1 cytokines? J Am Acad Dermatol 39(6):940
128. Voelter-Mahlknecht S, Bauer J, Metzler G, Fierlbeck G, Rassner G (2005) Bullous variant of Sweet's syndrome. Int J Dermatol 44(11):946–947
129. Mijovic A, Novak A, Medenica L (1992) Sweet's syndrome associated with inversion of chromosome 3q in a patient with refractory anemia. Eur J Haematol 49(3):156–157
130. Takahama H, Kanbe T (2010) Neutrophilic dermatosis of the dorsal hands: a case showing HLA B54, the marker of Sweet's syndrome. Int J Dermatol 49(9):1079–1080
131. Jo T, Horio K, Migita K (2015) Sweet's syndrome in patients with MDS and MEFV mutations. N Engl J Med 372(7):686
132. Cohen PR, Kurzrock R (2002) Sweet's syndrome: a review of current treatment options. Am J Clin Dermatol 3(2):117–131
133. Seminario-Vidal L, Guerrero C, Sami N (2015]) Refractory Sweet's syndrome successfully treated with rituximab. JAAD Case Rep 1(3):123–125
134. Hashemi SM, Fazeli SA, Vahedi A, Golabchifard R (2016) Rituximab for refractory subcutaneous Sweet's syndrome in chronic lymphocytic leukemia: a case report. Mol Clin Oncol 4(3):436–440
135. Agarwal A, Barrow W, Selim MA, Nicholas MW (2016) Refractory subcutaneous sweet syndrome treated with adalimumab. JAMA Dermatol. 152(7):842
136. Muhammed K, Nandakumar G, Thomas S (2004) Granulomatous cheilitis evolving into Melkersson-Rosenthal syndrome with bilateral facial palsy. Indian J Dermatol Venereol Leprol 70(5):313–314
137. Dummer W, Lurz C, Jeschke R, Meissner N et al (1999) Granulomatous cheilitis and Crohn's disease in a 3-year-old boy. Pediatr Dermatol 16(1):39–42
138. Oliveira AM, Martins M, Martins A, Ramos de Deus J (2016) Granulomatous cheilitis associated with Crohn's disease. Am J Gastroenterol 111(4):456
139. White A, Nunes C, Escudier M, Lomer MC, Barnard K, Shirlaw P et al (2006) Improvement in orofacial granulomatosis on a cinnamon- and benzoate-free diet. Inflamm Bowel Dis 12(6): 508–514
140. Inui S, Itami S, Katayama I (2008) Granulomatous cheilitis successfully treated with roxithromycin. J Dermatol 35:244–245
141. Williams PM, Greenberg MS (1991) Management of cheilitis granulomatosa. Oral Surg Oral Med Oral Pathol 72(4):436–439
142. Fdez-Freire LR, Serrano Gotarredona A, Bernabeu Wittel J, Pulpillo Ruiz A, Cabrera R, Navarrete Ortega M et al (2005) Clofazimine as elective treatment for granulomatous cheilitis. J Drugs Dermatol 4(3):374–377
143. Hindryckx P, Novak G, Bonovas S, Peyrin-Biroulet L, Danese S (2017) Infection risk with biologic therapy in patients with inflammatory bowel disease. Clin Pharmacol Ther 102:633–641
144. Shah ED, Farida JP, Siegel CA et al (2017) Risk for overall infection with anti-TNF and anti-integrin agents used in IBD: a systematic review and meta-analysis. Inflamm Bowel Dis 357:570–577
145. Thayu M, Markowitz JE, Mamula P et al (2005) Hepatosplenic T-cell lymphoma in an adolescent patient after immunomodulator and biologic therapy for Crohn disease. J Pediatr Gastroenterol Nutr 40(2):220–222
146. Beaugerie L, Brousse N, Bouvier AM et al (2009) Lymphoproliferative disorders in patients receiving thiopurines for inflammatory bowel disease: a prospective observational cohort study. Lancet 357:1617–1625
147. Seror R, Mariette X (2017) Malignancy and the risks of biologic therapies: current status. Rheum Dis Clin North Am 357:43–64
148. Axelrad J, Bernheim O, Colombel JF et al (2016) Risk of new or recurrent cancer in patients with inflammatory bowel disease and previous cancer exposed to immunosuppressive and anti-tumor necrosis factor agents. Clin Gastroenterol Hepatol 357:58–64
149. Shovman O, Tamar S et al (2018) Diverse patterns of anti-TNF-α-induced lupus: case series and review of the literature. Clin Rheumatol 37(2):563–568
150. Kemanetzoglou E, Andreadou E (2017) CNS demyelination with TNF-α blockers. Curr Neurol Neurosci Rep 17(4):36
151. Cleynen I, Van Moerkercke W, Billiet T et al (2016) Characteristics of skin lesions associated with anti-tumor necrosis factor therapy in patients with inflammatory bowel disease: a cohort study. Ann Intern Med 357:10–22
152. Guerra I, Pérez-Jeldres T, Iborra M et al (2016) Incidence, clinical characteristics, and management of psoriasis induced by anti-TNF therapy in patients with inflammatory bowel disease: a nationwide cohort study. Inflamm Bowel Dis 357:894–901
153. Mourad AA, Boktor MN, Yilmaz-Demirdag Y, Bahna SL (2015) Adverse reactions to infliximab and the outcome of desensitization. Ann Allergy Asthma Immunol 115(2):143–146
154. Rutgeerts P, Schreiber S, Feagan B et al (2008) Certolizumab pegol, a monthly subcutaneously administered Fc-free anti-TNFalpha, improves health-related quality of life in patients with moderate to severe Crohn's disease. Int J Color Dis 23(3):289–296
155. Clowse ME, Wolf DC, Förger F, Cush JJ, Golembesky A, Shaughnessy L, De Cuyper D, Mahadevan U (2015) Pregnancy outcomes in subjects exposed to certolizumab pegol. J Rheumatol 42(12):2270–2278