



Contents lists available at ScienceDirect

Allergology International

journal homepage: <http://www.elsevier.com/locate/alit>

Letter to the Editor

Skin tests and immunohistochemical analyses of erythroderma caused by sodium bisulfite

Dear Editor,

Although sulfites act as antioxidants and are widely used as preservatives in many drugs, foods, and cosmetics, they can invoke adverse responses, such as bronchial asthma-like symptoms, anaphylactic shock, and erythema.^{1–5} Some patients show adverse responses via allergic reactions, and others show them via mechanical stimulation.^{1–4} Despite the awareness regarding sulfite-related adverse effects, no specific diagnostics tests and classification guidelines exist for these reactions.^{1–3,5,6} Moreover, there are several forms of sulfites, such as sodium bisulfite (NaHSO_3), sodium metabisulfite ($\text{Na}_2\text{S}_2\text{O}_5$), and sodium sulfite (Na_2SO_3) (Fig. 1A–C).⁶ Whether these sulfites may react similarly remains unclear.⁶ To the best of our knowledge, we present the first case with erythroderma caused by an intravenous injection containing sodium bisulfite. Additionally, we investigated the suitability of tests to diagnose adverse responses to sulfites and potential cross-reactivity between sulfites.

Our patient was a 71-year-old woman with no history of allergies. She received an intravenous injection containing a mixture of chondroitin sulfate sodium and sodium salicylate (Kashilon®), and an extract from inflamed cutaneous tissue of rabbits inoculated with vaccinia virus (Neurotropin®) to treat cold symptoms. The next morning, erythema with pruritus occurred all over her body (Fig. 1D, E). Neither pustules, plaques, nor clear lymphadenopathies were found. Blood test results were normal, including autoantibodies, except for the increased blood eosinophil count (693/ μl). We ruled out infection-associated eruptions, acute generalized exanthematous pustulosis, psoriasis, parapsoriasis, and Ohfuiji's disease, which can also present erythroderma. Histopathological examination showed liquefaction degeneration in the basal layer of the epidermis; eosinophils surrounded the blood vessels of the dermis (Fig. 1F). Immunohistochemical analyses revealed infiltration of CD3-positive lymphocytes consisting of CD4-positive and CD8-positive lymphocytes in superficial dermis (Fig. 1G–I). Oral antihistamine and steroid ointment were ineffective. However, systemic prednisolone (20 mg/day) cured the eruption.

After obtaining written informed consent, we tested the patients to identify the cause of erythroderma. For Neurotropin®, the patch test (as is), intracutaneous test (diluted 10-fold), and intravenous injection were negative. For Kashilon®, the patch test (as is) (Table 1) was positive (as defined by the recommendations of the International Contact Dermatitis Research Group).

Intracutaneous hypersensitivity test using a Kashilon® (diluted 10-fold and 100-fold) was positive. Therefore, the components of Kashilon® were examined. Patch tests with sodium salicylate and sodium chondroitin were negative. Oral provocation using each drug in the chondroitin sulfate sodium–sodium salicylate mixture (sodium salicylate, 200 mg; sodium chondroitin, 400 mg) was also negative.

Therefore, we suspected sodium bisulfite (a preservative in Kashilon®) as the potential inducer. The 1% sodium bisulfite patch test prepared in physiological saline¹ was positive (Table 1). Interestingly, however, oral provocation at a high dose (200 mg) was negative. The 0.1% of sodium bisulfite patch (Table 1), the skin prick, and intracutaneous tests (0.05%, 0.005%) were also negative.

We also studied other sulfites. While 1% sodium metabisulfite patch test was positive (Table 1), the oral provocation test (200 mg) was negative. For sodium sulfite, the patch (Table 1), intradermal (0.05%, 0.005%), and oral provocation tests (200 mg) were negative. Kashilon® formulation only contained sodium bisulfite. We, therefore, confirmed the diagnosis erythroderma caused by sodium bisulfite.

Prenner and Stevens first reported adverse reaction to sodium bisulfite used in foods and concluded that specific IgE antibody to sodium bisulfite caused the reaction.⁷ Some reports mentioned of bisulfite-induced asthmatic reactions caused by mouthwash that generated SO_2 within the oral cavity and pharynx.^{2,5} While the patients tested positive for some sulfite tests, other tests were negative.³ Giffon expressed a possibility of sulfite sensitivity caused by the combination of sulfites in foods³; however, oral provocation test using a combination of all materials showed a negative result in our study.

Sulfites may elicit adverse reactions via multiple mechanisms, manifesting as immediate (type I) IgE-mediated hypersensitivity reactions, delayed-type (type IV) hypersensitivity reaction, or reflex bronchoconstriction caused by sulfur dioxide (SO_2) gas.^{1,2,5–8} The 1% patch test was found suitable for drug eruptions caused by delayed-type hypersensitivity, prick or intracutaneous tests for immediate hypersensitivity, and inhalation tests that generate SO_2 for the mechanical stimulus-response to SO_2 related to asthma.^{1,2,5–8} Our findings were consistent with previous reports¹; the 1% patch test is suitable for delayed-type hypersensitivity. Notably, 1% patch test of sodium bisulfite on a healthy control showed the negative result.

Skin prick test, intracutaneous test, oral provocation test, or reflex bronchoconstriction caused by SO_2 gas could not confirm adverse reaction in our patient. We conjectured that same sulfite might elicit different types of hypersensitivity reactions in a patient

Peer review under responsibility of Japanese Society of Allergy.

<https://doi.org/10.1016/j.alit.2021.01.003>1323–8930/ Copyright © 2021, Japanese Society of Allergy. Production and hosting by Elsevier B.V. This is an open access article under the CC BY license (<http://creativecommons.org/licenses/by/4.0/>).

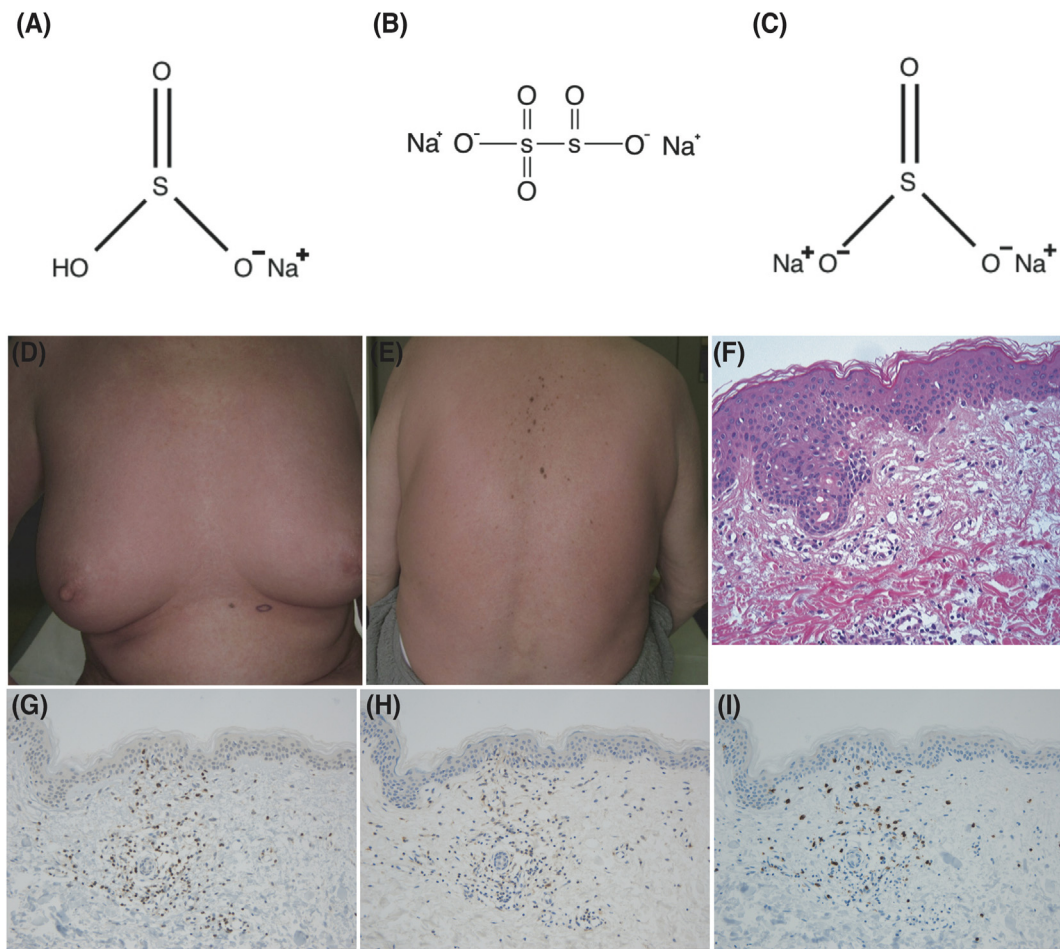

Fig. 1. (A–C) Structural formulae of sodium bisulfite (NaHSO_3) (A), sodium metabisulfite ($\text{Na}_2\text{S}_2\text{O}_5$) (B), and sodium sulfite (Na_2SO_3) (C). (D, E) Erythema with pruritus all over her body. (F) Histopathological examination of a specimen of the erythematous lesion from breast tissue revealing liquefaction degeneration in the basal layer of the epidermis; lymphocytic infiltration and eosinophils around the blood vessels of the dermis are also observed (H&E staining, original magnification, 200 $\times$). (G) Lymphocytes in the superficial dermis are positive to immuno-staining with CD3 (original magnification, 100 $\times$). (H) Lymphocytes in the superficial dermis are positive to immuno-staining with CD4 (original magnification, 100 $\times$). (I) Lymphocytes in the superficial dermis are positive to immuno-staining with CD8 (original magnification, 100 $\times$).

Table 1
The reactions of patch tests.

	%	48 h	72 h	7 days
Mixture of chondroitin sulfate sodium and sodium salicylate	as is	+	+	+
Sodium salicylate	0.1%	–	–	–
	1%	–	–	–
	10%	–	–	–
Sodium chondroitin	0.1%	–	–	–
	1%	–	–	–
	10%	–	–	–
Sodium bisulfite	1%	+	+	+
	0.1%	–	–	–
Sodium metabisulfite	1%	+	+	–
Sodium sulfite	1%	–	–	–

via immediate (type I) IgE-mediated hypersensitivity reaction or drug eruptions and contact dermatitis caused by delayed-type (type IV) hypersensitivity. Sodium bisulfite is an antioxidant and might be easily digestible due to chemical instability. However, this hypothesis should be tested in future studies. Skin tests in

our patient showed erythroderma caused by sodium bisulfite via delayed-type hypersensitivity.

One report has described that cross-reactivity between sulfites is very low since sulfite can be formed under appropriate conditions only.¹ Another report has described that the majority of patients showing a positive reaction to sodium metabisulfite are also positive to sodium sulfite.⁶ Interestingly, our case showed cross-reactivity between sodium bisulfite and sodium metabisulfite. Cross-reactivity might depend on the types of adverse responses to sulfites.

Vitamin B12, atropine, and sodium cromoglycate could prevent bronchospasm caused by sulfites, however, this is not effective with other types of reactions.³ Aggregating reports of rare cases is essential to investigate the potential risk of sulfites use.¹ Controlling reactions to sulfites by avoiding sulfite use remains challenging due to their widespread use.⁹ We educated our patient to check the components of drugs on the package insert, compulsorily before use.⁴

In conclusion, we report the first case of erythroderma caused by sodium bisulfite via delayed-type hypersensitivity reaction, which was diagnosed by the 1% patch test. We also observed cross-reactivity between sodium bisulfite and sodium metabisulfite.

Acknowledgements

None of the authors has any conflicts of interest or any financial ties to disclose.

Conflict of interest

The authors have no conflict of interest to declare.

Haruhiko Otsuka ^{a,b}, Takeshi Fukumoto ^{a,b,*}, Yoshihito Sasaki ^a, Atsuko Adachi ^a

^a Department of Dermatology, Hyogo Prefectural Kakogawa Medical Center, Hyogo, Japan

^b Division of Dermatology, Department of Internal Related, Kobe University Graduate School of Medicine, Kobe, Japan

* Corresponding author. Division of Dermatology, Department of Internal Related, Kobe University Graduate School of Medicine, 7-5-1 Kusunoki-cho, Chuo-ku, Kobe 650-0017, Japan.

E-mail address: fuku@med.kobe-u.ac.jp (T. Fukumoto).

References

1. Nagayama H, Hatamochi A, Shinkai H. A case of contact dermatitis due to sodium bisulfite in an ophthalmic solution. *J Dermatol* 1997;**24**:675–7.
2. Delohery J, Simmul R, Castle WD, Allen DH. The relationship of inhaled sulfur dioxide reactivity to ingested metabisulfite sensitivity in patients with asthma. *Am Rev Respir Dis* 1984;**130**:1027–32.
3. Giffon E, Vervloet D, Charpin J. [Suspicion on sulfites]. *Rev Mal Respir* 1989;**6**:303–10 (in French).
4. Raison-Peyron N, Roulet A, Dereure O. Occupational allergic contact dermatitis caused by sulfite in a seafood section worker of a supermarket. *Contact Dermatitis* 2019;**80**:412–4.
5. Stevenson DD. Oral challenges to detect aspirin and sulfite sensitivity in asthma. *N Engl J Allergy Proc* 1988;**9**:135–42.
6. Oliphant T, Mitra A, Wilkinson M. Contact allergy to sodium sulfite and its relationship to sodium metabisulfite. *Contact Dermatitis* 2012;**66**:128–30.
7. Prenner BM, Stevens JJ. Anaphylaxis after ingestion of sodium bisulfite. *Ann Allergy* 1976;**37**:180–2.
8. Werth GR. Inhaled metabisulfite sensitivity. *J Allergy Clin Immunol* 1982;**70**:143.
9. Wuthrich B, Kagi MK, Hafner J. Disulfite-induced acute intermittent urticaria with vasculitis. *Dermatology* 1993;**187**:290–2.

Received 10 September 2020

Received in revised form 22 December 2020

Accepted 4 January 2021

Available online xxx