



Full-mouth Oral Rehabilitation in a Titanium Allergy Patient Using Zirconium Oxide Dental Implants and Zirconium Oxide Restorations. A Case Report from an Ongoing Clinical Study.

Xavi Oliva, DDS, MSc

Clínica Oliva, Barcelona, Spain

Josep Oliva, DDS, MSc

Department of Periodontics, University of Barcelona, Barcelona, Spain

Josep D Oliva, PhD

Clínica Oliva, Barcelona, Spain



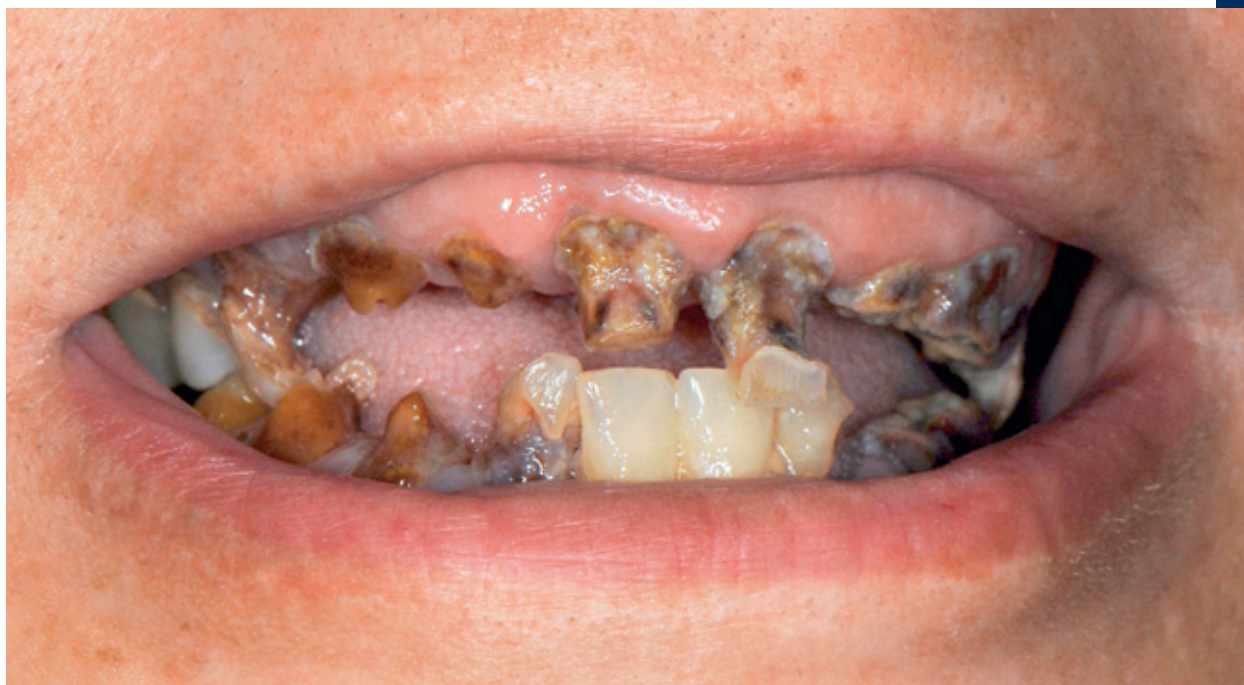

Correspondence to: Dr Xavi Oliva

Clínica Oliva Dental, Josep Umbert, 126 Granollers, Barcelona, Spain 08402; tel: +34 938705199; e-mail: info@clinicaoliva.com



Abstract

This case report describes the full-mouth oral rehabilitation of a titanium allergic patient. The patient was a young female with amelogenesis imperfecta who had generalized massive tooth destruction.

All teeth in the mouth were extracted and 15 CeraRoot acid-etched (ICE surface®) implants were placed (seven implants in the maxilla and eight implants in the mandible). No immediate temporaries were placed. Temporaries were placed 3 months after surgery, and

left in function for 2 months. The case was finally restored with zirconium oxide bridges and ceramic veneering (three bridges in the maxilla and another three in the mandible).

The 3-year follow-up showed good stability of soft tissues and bone level. Zirconium oxide implants and restorations might be an alternative for the oral rehabilitation of titanium allergic patients.

(Eur J Esthet Dent 2010;5:190–203)





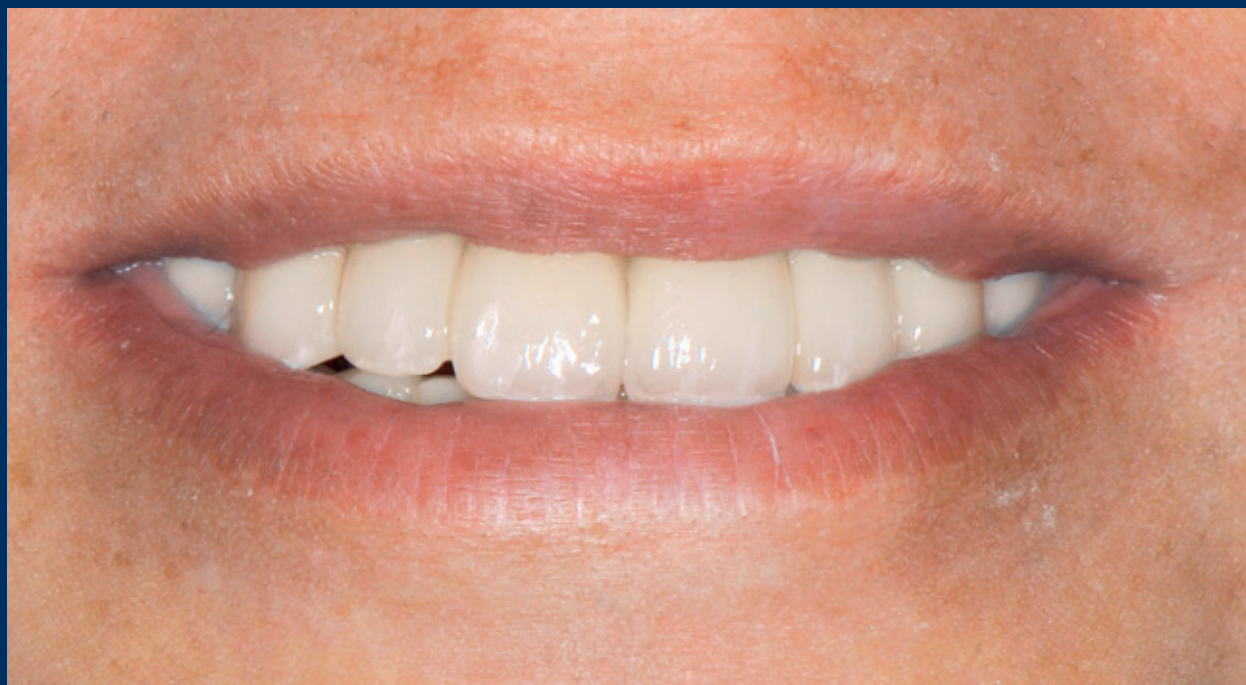

Introduction

The use of titanium (Ti) in medicine and dentistry has increased during the last three decades. Ti alloys have been widely used for dental implants, endoprotheses, pacemakers, stents, orthodontic brackets, and eyeglass frames. The material of choice for dental implants is commercially pure titanium due to its well-documented biocompatibility and suitability for tooling. This biocompatible material¹ has been used for about 30 years as implant substrate and has shown high success rates.²

The oxidized Ti implant surface has good corrosion behavior and good biocompatibility and osseointegration properties.² Therefore, Ti has been considered to be particularly suitable for use in both dental and prosthetic implantation.

Nevertheless, sporadic cases of Ti intolerance have been reported.³⁻¹¹ Skin testing has rarely detected positive reactions to Ti.^{3,6,12} Patch testing, which may itself induce sensitization of native T lymphocytes, in general has been validated only for epidermal antigen contact, and is relevant primarily for detecting dermal effects of hypersensitivity (contact dermatitis).¹³ On the other hand, *in vitro* testing with the lymphocyte transformation test (LTT) can detect both dermally and non-dermally sensitizing allergens. As an *in vitro* test, LTT cannot sensitize the patient. It has been used successfully to detect hypersensitivity leading to both local and systemic effects.¹⁴⁻¹⁹ In addition, several groups have documented the sensitivity, specificity, reproducibility, and reliability of this approach for detecting metal sensitization, in particular

in the optimized version of LTT called memory lymphocyte immunostimulation assay (MELISA®).²⁰⁻²⁶ Therefore, MELISA was selected for investigating and diagnosing hypersensitivity to Ti in the present patient.

A possible alternative to titanium might be tooth-colored materials such as ceramics.^{27,28} Ceramic materials are highly biocompatible and can be used as dental devices.²⁹ One ceramic material that has been used in the past as dental implants is aluminium oxide (Al₂O₃).³⁰⁻³² This material osseointegrated well but did not have sufficient mechanical properties for long-term loading, and the product was withdrawn from the market.

Recently, another ceramic material with potential for future use as a dental implant material was introduced. Zirconium oxide (ZrO₂), as a metal substitute, possesses good physical properties, like a high flexural strength (900 to 1200 MPa), hardness (1200 Vickers), and Weibull modulus (10 to 12).³³⁻³⁵ Furthermore, its biocompatibility as a dental implant material has been demonstrated in several animal investigations.³⁶⁻⁴³ Also, *in vitro* experiments showed that the material is capable of withstanding simulated long-term load, however the mechanical properties of zirconium seem to be influenced by mechanical preparation of the material.^{40,44,45} Moreover, the exposure of zirconium implants to the artificial mouth has not demonstrated statistically significant effects on the mean fracture strength values of the implants.⁴⁵ Kohal et al⁴⁶ published a case report of a machined zirconium implant and zirconium crown in one patient achieving an excellent esthetic result. Modern

Fig 1 Scanning electron micrographs of CeraRoot with ICE surface. Left: $\times 5000$; right: $\times 20,000$.

implant research shows that a rough surface topography is desirable to enhance the bone integration process,⁴⁷ but the turning of zirconium rods results in a relatively smooth surface. Along these lines, Sennerby et al⁴³ demonstrated a better implant retrieval torque resistance of porous zirconium surfaces in rabbits, and similar results were obtained by Gahlert et al.⁴⁸ In a systematic review, Wenz et al⁴⁴ concluded that osseointegration of Y-TZP (yttria-stabilized tetragonal zirconia polycrystal) implants might be comparable to that of titanium implants; modifications of surfaces have the potential to improve initial bone healing and resistance to removal torque; low-temperature degradation might affect the behavior of Y-TZP, although it remains under investigation; and long-term clinical trials are needed to evaluate the clinical performance of Y-TZP implants before the implants are used for routine clinical use.

Regarding the long-term performance of Y-TZP-based restorations, there

may be major differences between the systems used. Larsson et al⁴⁹ reported that some systems might have an unacceptable amount of veneering porcelain fractures.

In a recent publication,⁵⁰ the present authors reported the 1-year follow-up preliminary results of an ongoing clinical study with CeraRoot (Oral Iceberg, Barcelona, Spain) zirconium implants, and the success rate was comparable to titanium implants. This ongoing investigation started with two kinds of rough surfaces (one coated and one non-coated), and after the new development of the acid-etched surface (ICE) it was also included in the study. Moreover, the present authors⁵¹ have shown the esthetic potential of this implant system in a highly esthetically demanding case. The present case report is part of the ongoing clinical investigation with the ICE surface (see Figure 1) and is the first publication to report a full-mouth oral rehabilitation with ZrO₂ implants and ZrO₂ restorations.



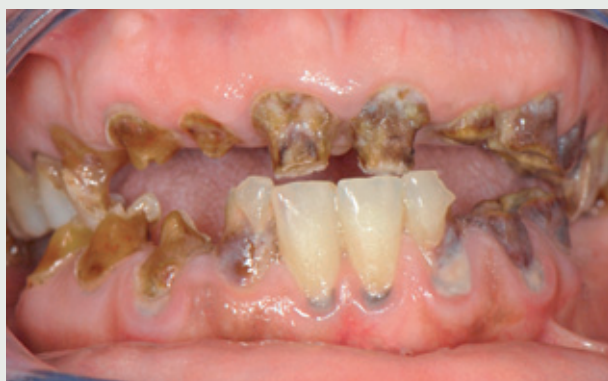

Fig 2 Initial situation: extensive tooth deterioration.



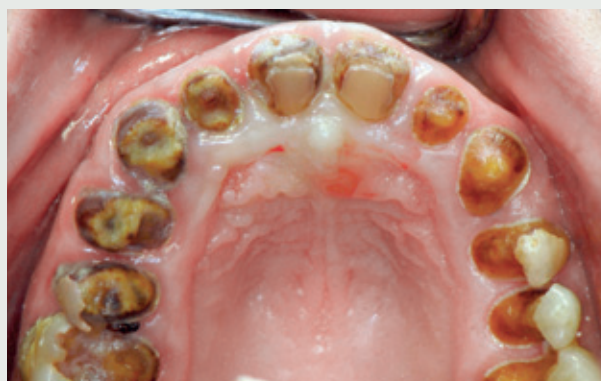

Fig 3 Occlusal view: note the minimal remaining sound coronal tooth structure.

Case presentation

A 38-year-old female with titanium allergy and severe general amelogenesis imperfecta was referred to our office for a full-mouth oral rehabilitation with zirconium oxide implants. The patient reported that her teeth started to deteriorate after her first pregnancy at age 28 and that they had been subsequently neglected as she had been free of pain. Regarding the titanium allergy, the patient presented a history of skin inflammatory reaction, redness, and itching in contact with rings, earrings, eyeglass frames and any prolonged skin-metal contact. For this reason, her dermatologist performed a lymphocyte proliferation test called MELISA (Melisa Medical, Sweden), to get a diagnosis. The tests confirmed her high positive reaction to different metals including titanium (SI = 40). Although there is no clear scientific evidence of allergies with titanium dental implants, the patient's dermatologist advised her not to have titanium dental implants placed nor any other metal restoration due to her history of

skin-metal reactions. The patient reported smoking five cigarettes per day and, besides her skin allergy, there was no other relevant medical history.

Initial examination

The initial examination revealed the extensive tooth breakdown (Figs 2 and 3); generalized dental plaque and gingivitis; no periodontal pockets in any site of the mouth (≤ 3 mm of probing depth); and absence of teeth 46, 47, 35, 36, and 37. The remaining structure of the maxillary and mandibular incisors suggested that her dentition would have an optimal overjet and overbite, and the dental midline was centered with the face and lips. There was a loss of occlusal vertical dimension due to the extensive tooth breakdown. The patient had a gummy smile (Fig 4). The panoramic radiograph (Fig 5) confirmed the extensive tooth destruction and the preservation of the alveolar ridge, except for a moderate resorption in the areas with absent teeth. A chronic periapical



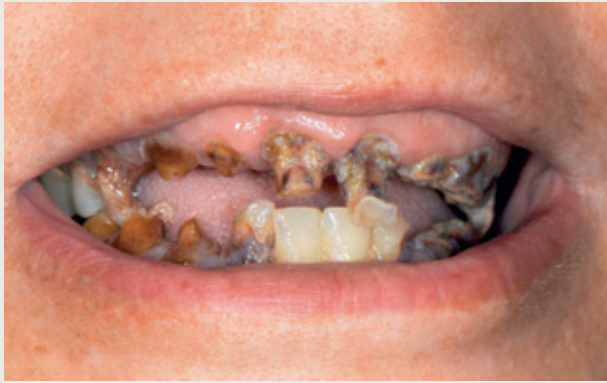

Fig 4 Smile at the initial situation. Note the gummy smile.

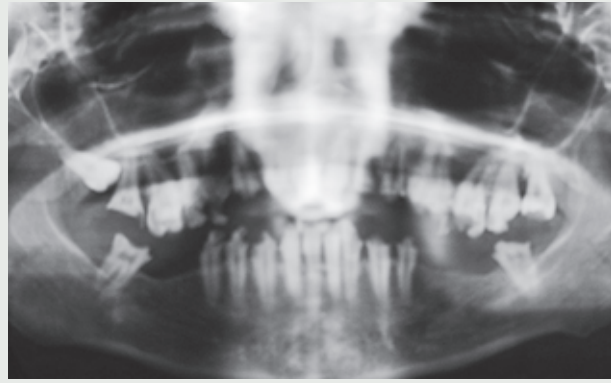

Fig 5 Panoramic radiograph of the initial situation.

Table 1 CeraRoot implant types and indications.

CeraRoot 14	CeraRoot 12	CeraRoot 11	CeraRoot 21	CeraRoot 16
				
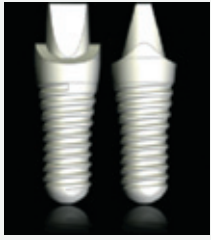

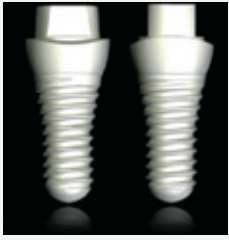

For premolars	For mandibular and maxillary lateral incisors	For maxillary central incisors and canines	For small maxillary central incisors and canines	For molars

lesion and fistula was detected in canine 13. At this point, all of the dentition was considered to be non-restorable. Alginate impressions were made, and centric relation records and a face-bow registration were taken to mount study casts in the articulator.

Treatment plan

The preoperative planning was conducted with a diagnostic waxup to have

an idea of the treatment objective. This model was then duplicated to fabricate vacuum surgical stents that would serve as a reference during surgery.

All teeth were to be extracted, and implants placed in order to support a fixed oral rehabilitation. ZrO₂ implants (CeraRoot system, see Table 1) and restorations were to be used. These are one-piece implants with five different shapes depending on the tooth to be restored. The plan was to extract all teeth of the maxilla and immediately place the im-

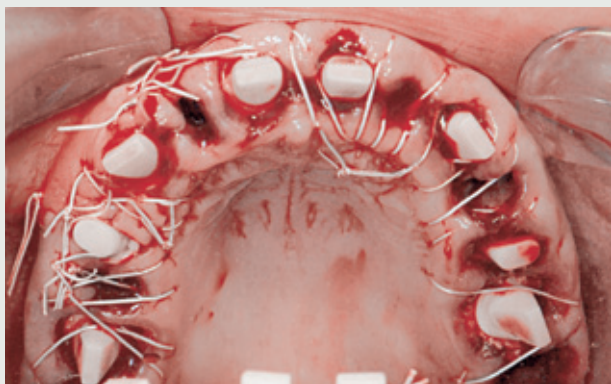

Fig 6 Occlusal view after the maxilla surgery.



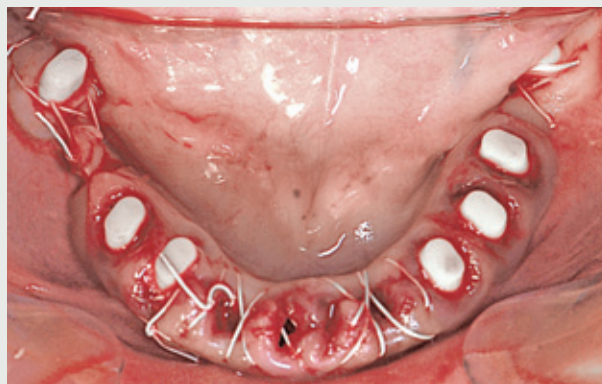

Fig 7 Occlusal view of the mandible surgery.

plants, and 15 days later proceed with the mandible. No immediate provisional restorations were planned in this case because there is no available scientific evidence and no long-term results of full-mouth oral rehabilitations with ZrO₂ implants and immediate function. It was estimated that the healing phase could be around 3 months for optimal implant integration and soft tissue stability.⁵² Moreover, the authors did not feel safe placing provisional restorations for a long period with temporary cementation, and having to deal with decementations and possible implant failures. In complex cases, treatment safety is the first priority. The risk of prematurely overloading the ZrO₂ implant abutments was addressed and the authors considered it much lower than immediate temporary restorations.

Temporary bridges were planned for a later stage (3 months post-surgery), after soft tissue healing and implant osseointegration had occurred.

Surgery

Minimally invasive surgery was planned with immediate flapless implant placement into the extraction sites wherever possible, except for the area of maxillary right canine where an apical cyst was present, and in the edentulous areas of the posterior mandible. These latter areas were treated with a conventional flap approach. Since the old occlusion of the patient was an incisal Class I, and midline was correct, the implants were placed exactly in the same position and inclination of the natural dentition (Figs 6 and 7). However, in the anterior maxilla, the drill preparation was done slightly in the palatal wall of the alveolar socket to engage more palatal bone and avoid implant fenestration in the apical region.

The surgery was started in the maxilla. The central and lateral incisors were extracted and two 12 mm CeraRoot 11 implants (thread diameter 4.8 to 6 mm) were placed. The implant sites were carefully prepared and the surgical stents were used to verify correct implant positioning. In the anterior region, it is particularly important that these im-



plants are oriented to the incisal edge in order to facilitate restoration with an optimal esthetic result. Next, the canines were extracted and another CeraRoot 11 implant was placed in the area of tooth 23. The periapical lesion and fistula of canine 13 had resorbed the apical third of the buccal cortical plate. For this reason, a trapezoidal flap was raised in this area. The apical cyst was carefully debrided and irrigated with saline solution. A CeraRoot 11 implant was placed and then a bone graft was performed. Autogenous bone from the drilling sites was placed immediately on the surface of the implant. A second layer of Bio-Oss® (Geistlich, Wolhusen, Switzerland) was placed on top of the autogenous bone. Then a Bio-Gide® (Geistlich) membrane was placed on top and the flap was closed with Gore-Tex sutures (W L Gore & Associates, Flagstaff, AZ, USA). Next, the maxillary premolars and molars were extracted. CeraRoot 14 implants (thread diameter 3.5 to 4.8 mm) were placed in the areas of teeth 14, 15, and 24. Two CeraRoot 11 implants were placed in the areas of teeth 16 and 26, where a Summer's osteotome sinus elevation with bone graft (Bio-Oss) was performed.

At the end of the surgical intervention, the soft tissues around implants and extraction sockets were very mobile, and for this reason sutures were placed across the alveolar ridge to stabilize the soft tissues, especially around implants.

The patient was asked to be on a soft diet for 2 months to minimize loading on the implants. The potential risk of implant failure upon premature loading was discussed clearly with the patient and she

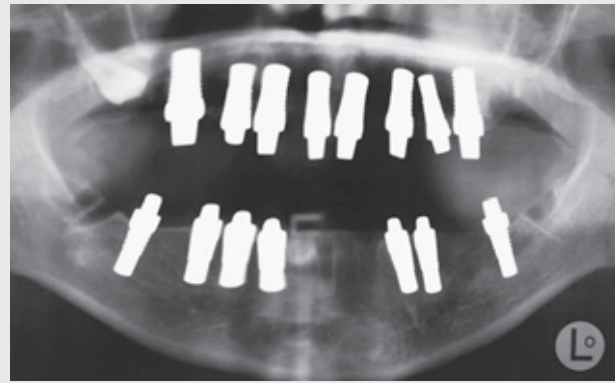

Fig 8 Postoperative panoramic radiograph.

expressed her full commitment to the treatment and postoperative regime.

The patient was advised to quit smoking for 15 days before and after surgery. The postoperative panoramic radiograph revealed good positioning of the implants (Fig 8).

The patient was seen 15 days later for the mandibular surgery. Extractions were performed without raising any flaps and immediate implants (CeraRoot 14) were placed in the extraction sockets of teeth 45, 44, 43, 33, and 34 (Fig 7). Sutures were placed to close the extraction sockets in the incisal region. The implants in the areas of teeth 47 and 37 were placed after raising a trapezoidal flap from the first- to third-molar area. Sutures were placed to close the wound. Postoperative instructions that were identical to those following the maxilla surgery were given to the patient.

Healing period

During the healing period, the patient was asked to maintain regular hygiene after meals with a soft surgical toothbrush.



Fifteen days after surgery, the sutures in the mandible were removed. Three weeks after surgery the clinical aspect of the soft tissues was very satisfactory. Two months after surgery the soft tissue was healed (Fig 9). The implants were evaluated and there was no pain on percussion or mobility detected.

Temporary restoration

Two months after surgery, some implants presented with soft tissue lying on the shoulder of the implants. This soft tissue was removed with the aid of an electroscalpel, and impressions were taken directly with a polyether (Impregum™, 3M ESPE, Neuss, Germany) and without any implant preparation. A full-mouth waxup was made (Fig 10), and with this a silicon index. The silicon index was filled with a dual cured resin-based material (Pro-temp™ Garant, 3M ESPE) and adapted to the maxilla and mandible. The temporary restoration was then polished and cemented on to the implants with GC Temp cement to (GC America Alsip, IL, USA) (Fig 11).

The patient was allowed to adapt to the new occlusion and vertical dimension whilst special attention was given to verify stability of the occlusal scheme, as well as to the esthetics and phonetics over time. With this in mind, the patient's occlusion was evaluated every week for 1 month. Minor adjustments of the occlusion and esthetics were made as necessary in order to establish a good template for the final restorations.

Final reconstruction

The final impressions were taken directly with a polyether (Impregum) without the need for any implant abutment preparation or retraction cords. The temporary restoration served as a guide for designing the final zirconia bridges (CeraCrown, Oral Iceberg), which were finally characterized with a ceramic layering technique (IPS e-max, Ivoclar Vivadent, Schaan, Liechtenstein). The six bridges were cemented with resin-reinforced glass-ionomer cement (FujiCEM, GC America). The case was finalized with anterior incisal guidance and a cuspid lateral guidance (Fig 12).

Follow-up

Three years after final cementation, the ZrO₂ implants and bridges were stable and the patient expressed her satisfaction (Fig 13). The panoramic radiograph (Fig 14) shows the accuracy of the marginal fit of the restoration and the stability of bone level around the implant. The gummy smile (Fig 15) and the lip support were improved (Fig 16).

Discussion

Titanium dental implants are today the gold standard for oral rehabilitations. Nevertheless, for patients suspected of metal hypersensitivity, diagnosis of metal allergies with the LTT should be considered. This test has proven to be the best way to diagnose skin and systemic Ti allergies, although its relation to Ti dental implants has not been scientifically demonstrated.



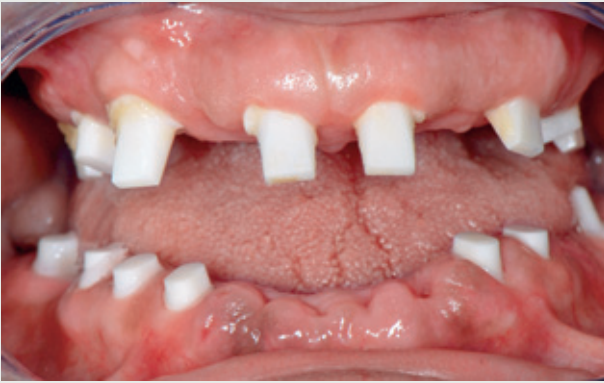

Fig 9 Soft tissue aspect 2 months after surgery.



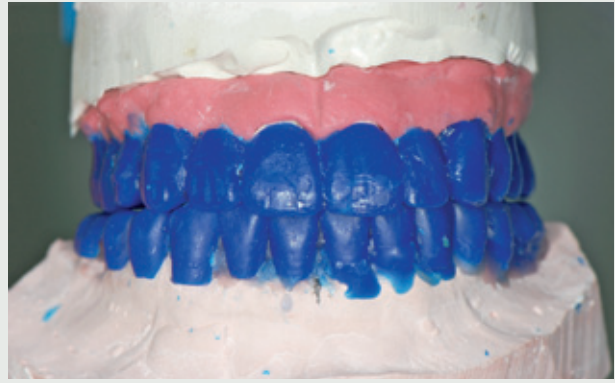

Fig 10 Waxup of the temporary rehabilitation.



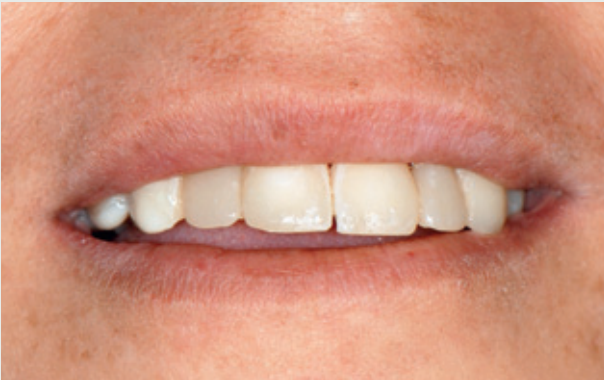

Fig 11 Resin temporaries in place 3 months after surgery.



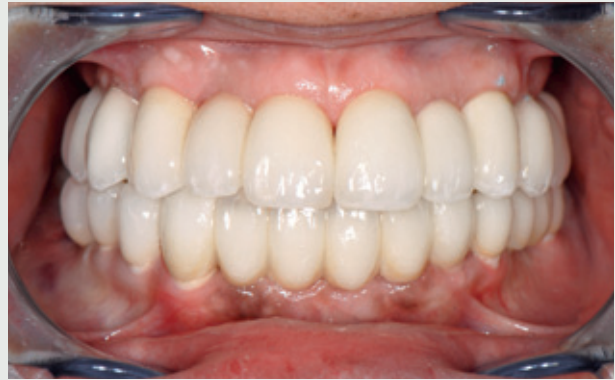

Fig 12 Cementation of the ZrO₂ bridges.



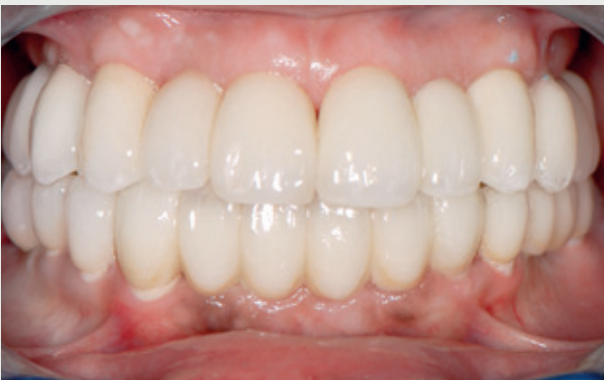

Fig 13 Note the stability of soft tissues at the 3-year follow-up.

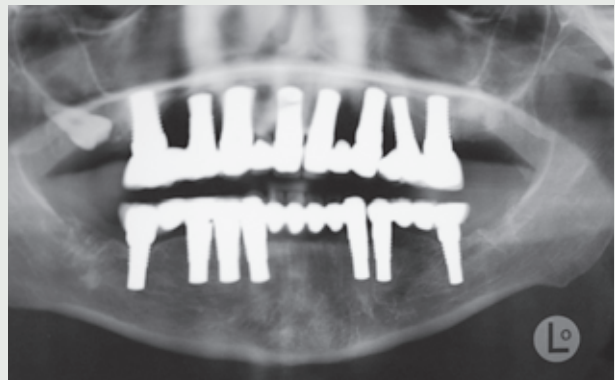

Fig 14 Panoramic radiograph at the 3-year follow-up.



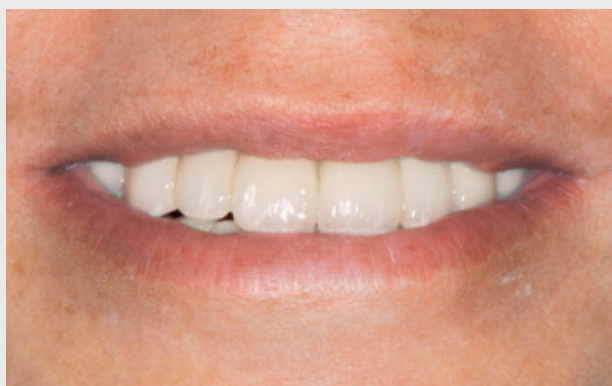

Fig 15 Smile appearance at the 3-year follow-up.



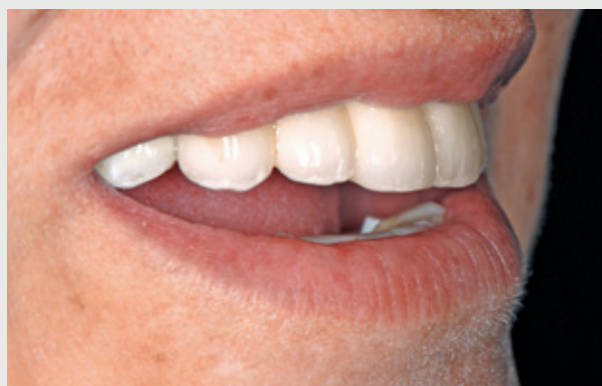

Fig 16 Lateral aspect of the smile.

ZrO₂ implants may offer a good alternative to Ti implants in appropriate cases. The biocompatibility of ZrO₂ material is generally accepted and rough surface ZrO₂ implants seem to have improved bone-to-implant contact scores when compared with smooth surface ZrO₂ implants. However, the long-term prognosis of the CeraRoot acid-etched (ICE) surface is yet to be demonstrated. The mechanical properties of ZrO₂ dental implants have also been studied in different publications. It has been shown that ZrO₂ implants have sufficient strength to be used as dental implants. However, preparation with diamond burs might alter this mechanical strength and compromise the long-term integrity of implants.⁴⁵ For this reason, it may be prudent to use ZrO₂ dental implants that require no preparation. Y-TZP low-temperature degradation, and chipping of porcelain veneering are issues that still remain under investigation.

During the healing phase of the present case report, no temporary restoration was placed until the implants had achieved good osseointegration.

No scientific evidence, experience or long-term results are available today to support immediate function with ZrO₂ implants in full-mouth oral rehabilitations. For this reason, the authors decided not to provide immediate provisionalization and function. The authors considered the present case very challenging and it was also expressed to the patient. In order to avoid premature function and overload of the implants, especially in the grafted areas, the patient was left on a soft diet for 2 months until complete osseointegration had occurred. Whilst this approach, without any immediate provisionalization, might not be accepted by the majority of today's patients, there may be an indication for special treatment approaches in such cases. In addition, future research may also validate immediate provisionalization of ZrO₂ implants as a possible treatment protocol. The potential risk of implant failure could have been reduced by performing the surgeries by quadrants or even sextants. However, the total treatment time would have also been greatly increased. Finally, the risk of implant fail-



ure due to premature overloading was considered to be acceptable and reasonable given the patient's treatment commitment.

Regarding the prognosis of CeraRoot ZrO₂ implants with ICE surface, there are no published long-term clinical data. This case report is part of an ongoing clinical study⁵⁰ of which preliminary results have been published previously. The 5-year follow-up will soon be published with an expected success rate of around 95%. Moreover, no implant fractures, peri-implantitis, or bone loss have been reported. Prosthetically, no fractures of any zirconia substructure have occurred, and chipping of the veneering porcelain was very rare. This was attributed to well-designed zirconia frameworks with special attention given to providing the correct support to the porcelain on the occlusal, lingual, and interproximal aspects of the restorations.

Conclusions

Although this paper represents a case report from an ongoing clinical study, it shows that even complex and highly esthetically demanding cases can be treated successfully with ZrO₂ implants and ZrO₂ restorations. To the authors' knowledge, the present article is the first to report a full-mouth oral rehabilitation with ZrO₂ implants and ZrO₂ restorations. Although the little available scientific evidence concerning ZrO₂ implants is very promising, long-term investigations are needed to demonstrate the success, stability, and integrity of CeraRoot ICE surface implants.

References

1. Kasemo B, Lausmaa J. Biomaterials and implant surfaces: a surface science approach. *Int J Oral Maxillofac Implants* 1988;3: 247-259.
2. Kasemo B, Lausmaa J. Biomaterials and interfaces. In: Naert I, van Steenberghe D, Worthington P (eds). *Osseointegration in Oral Rehabilitation*. London: Quintessence, 1993:63-75.
3. Abdallah HI, Balsara RK, O'Riordan AC. Pacemaker contact sensitivity: clinical recognition and management. *Ann Thorac Surg* 1994;57:1017-1018.
4. Berglund F, Carlmark B. Yellow nail syndrome in patients with titanium and gold implants. *Toxicol Lett* 1999;S1:53.
5. Dörner T, Haas J, Loddenkemper C, Von Baehr V, Salama A. *Nat Clin Pract Rheumatol* 2006;2:53-56.
6. Lalor PA, Revell P, Gray AB, Wright S, Railton GT, Freeman MA. Sensitivity to titanium: a cause of implant failure? *J Bone Joint Surg Br* 1991;73:25-28.
7. Thomas P, Bandl W-D, Maier S, Summer B, Przybilla B. Hypersensitivity to titanium osteosynthesis with impaired fracture healing, eczema, and T-cell hyperresponsiveness *in vitro*: case report and review of the literature. *Contact Dermatitis* 2006;55:199-202.
8. Viraben R, Boulinguez S, Alba C. Granulomatous dermatitis after implantation of a titanium containing pacemaker. *Contact Dermatitis* 1995;33:437.
9. Du Preez LA, Bütow KW, Swart TJ. Implant failure due to titanium hypersensitivity/allergy? Report of a case. *SADJ* 2007;62:24-25.
10. Flatebø RS, Johannessen AC, Grønningsaeter AG, Bøe OE, Gjerdet NR, Grung B, Leknes KN. Host response to titanium dental implant placement evaluated in a human oral model. *J Periodontol* 2006; 77:1201-1210.
11. Holgers KM, Thompson P, Tjellström A. Persistent irritation of the soft tissue around an osteointegrated titanium implant. Case report. *Scand J Plast Reconstr Surg Hand Surg* 1994;28: 225-230.
12. Peters MS, Schroeter AL, van Hale HM, Broadbent JC. Pacemaker contact sensitivity. *Contact Dermatitis* 1984;11:214-218.
13. Koch P. Kontakallergien bei Metallarbeitern (in German). *Dermatosen Occup Environ* 1996;44:62-67.
14. Halpern B, Amache N. Diagnosis of drug allergy *in vitro* with the lymphocyte transformation test. *J Allergy* 1967;40:168-181.
15. Müller K. BfArM verfolgt Strategien der Vergangenheit (in German). *Z f Umweltmed* 2002;3: 128-133.



16. Müller KE. Zwei Episoden eines Guillain-Barré-Syndrom (GBS) nach Roxithromycin und Mercurius solubilis (in German). Umwelt Medizin Gesell 2003;16:101-102.
17. Müller K, Valentine-Thon E. Hypersensitivity to titanium: Clinical and laboratory evidence. Neuro Endocrinol Lett 2006;27(Suppl 1):31-35.
18. Stejskal VDM, Forsbeck M, Nilsson R. Lymphocyte transformation test for diagnosis of isothiazolinone allergy in man. J Invest Dermatol 1990;94:798-802.
19. Warrington RJ, Tse KS. Lymphocyte transformation studies in drug hypersensitivity. Can Med Assoc J 1979;120:1089-1094.
20. Bartram F, Donate H-P, Müller K et al. Significance of the patch test and the lymphocyte transformation test in the diagnostics of type IV sensitization. Statement of the German Professional Association for Environmental Medicine (in German with English abstract). J Lab Med 2006;30:101-106.
21. Hallab N, Merritt K, Jacobs JJ. Metal sensitivity in patients with orthopedic implants. J Bone Joint Surg Am 2001;83:428-436.
22. Stejskal VD, Danersund A, Lindvall A et al. Metal-specific lymphocytes: biomarkers of sensitivity in man. Neuro Endocrinol Lett 1999;20:289-298.
23. Stejskal VDM, Cederbrant K, Lindvall A, Forsbeck M. MELISA – an *in vitro* tool for the study of metal allergy. Toxicol In Vitro 1994;8:991-1000.
24. Valentine-Thon E, Schiwar H-W. Validity of MELISA® for metal sensitivity testing. Neuro Endocrinol Lett 2003;24:57-64.
25. Valentine-Thon E, Sandkamp M, Müller K, Guzzi G, Hartmann T. Metallsensibilisierung: Nachweis, Validierung und Verlaufskontrolle mittels Lymphozyten-Transformations-Test (LTT-MELISA®) (in German). Zs f Orthomol Med 2005;1:12-15.
26. Valentine-Thon E, Müller K, Guzzi G, Kreisel S, Ohnsorge P, Sandkamp M. LTT-MELISA® is clinically relevant for detecting and monitoring metal sensitivity. Neuro Endocrinol Lett 2006;27(Suppl 1):17-24.
27. Heydecke G, Kohal R, Glaser R. Optimal esthetics in single-tooth replacement with the Re-Implant system: a case report. Int J Prosthodont 1999;12:184-189.
28. Wohlwend A, Studer S, Schärer P. The zirconium oxide abutment—a new all-ceramic concept for esthetically improving suprastructures in implantology (in German). Quintessenz Zahntech 1996;22:364-381.
29. Silva VV, Lameiras FS, Lobato ZI. Biological reactivity of zirconia-hydroxyapatite composites. J Biomed Mater Res 2002;63:583-590.
30. Schulte W, d'Hoedt B. 13 years of the Tübingen implant system made by Frialit—additional results (in German). Zeitschrift Zahnärztliche Implantologie 1988;3:167-172.
31. Schulte, W. The intra-osseous Al₂O₃ (Frialit) Tuebingen Implant. Developmental status after eight years (I-III). Quintessence Int 1984;15:1-39.
32. De Wijs FLJA, Van Dongen RC, De Lange GL. Front tooth replacement with Tübingen (Frialit) implants. J Oral Rehabil 1994;21:11-26.
33. International Organization for Standardization. Implants for surgery—ceramic materials based on Ytria stabilized tetragonal zirconium (Y-TZP). ISO 13356, 1997.
34. Piconi C, Burger W, Richter HG et al. Y-TZP ceramics for artificial joint replacements. Biomaterials 1998;19:1489-1494.
35. Stevens R. Zirconia and Zirconia Ceramics. An Introduction to Zirconium, ed 2. London, Litho 2000,1986:1-51.
36. Albrektsson T, Hansson HA, Ivarsson B. Interface analysis of titanium and zirconium bone implants. Biomaterials 1985;6:97-101.
37. Akagawa Y, Ichikawa Y, Nikai H, Tsuru H. Interface histology of unloaded and early loaded partially stabilized zirconium endosseous implant in initial bone healing. J Prosthet Dent 1993;69:599-604.
38. Akagawa Y, Hosokawa R, Sato Y, Kamayama K. Comparison between freestanding and tooth-connected partially, stabilized zirconium implants after two years' function in monkeys: a clinical and histological study. J Prosthet Dent 1998;80:551-558.
39. Ichikawa Y, Akagawa Y, Nikai H. Tissue compatibility and stability of a new zirconium ceramic *in vivo*. J Prosthet Dent 1992;68:322-326.
40. Kohal RJ, Papavasiliou G, Kamposiora P, Tripodakis A, Strub JR. Three-dimensional computerized stress analysis of commercially pure titanium and yttrium-partially stabilized zirconium implants. Int J Prosthodont 2002;15:189-194.
41. Kohal RJ, Hürzeler MB, Mota LF, Klaus G, Caffesse RG, Strub JR. Custom-made root analogue titanium implants placed into extraction sockets: an experimental study in monkeys. Clin Oral Implants Res 1997;8:386-392.
42. Kohal RJ, Weng D, Bächle M, Strub J. Loaded custom-made zirconium and titanium implants show similar osseointegration. J Periodontol 2004;75:1262-1268.



Not for Publication

43. Sennerby L, Dasmah A, Larsson B, Iverhed M. Bone tissue responses to surface-modified zirconium implants: a histomorphometric and removal torque study in the rabbit. *Clin Implant Dent Relat Res* 2005;7(Suppl 1):13-20.
44. Wenz HJ et al. Osseointegration and clinical success of zirconia dental implants: a systematic review. *Int J Prosthodont* 2008;21:27-36.
45. Andreiotelli M. Survival rate and fracture resistance of zirconium dioxide implants after exposure to the artificial mouth: an *in-vitro* study. Inaugural dissertation [thesis]. Freiburg: Universitat Freiburg, 2006.
46. Kohal RJ, Klaus G. A zirconium implant/zirconium crown system: a case report. *Int J Periodontics Restorative Dent* 2004;24:147-153.
47. Wennerberg A. On surface roughness and implant incorporation [thesis]. Göteborg: University Göteborg, 1996.
48. Gahlert M, Gudehus T, Eichhorn S, Steinhauser E, Knia H, Erhardt W. Biomechanical and histomorphometric comparison between zirconium implants with varying surface textures and a titanium implant in the maxilla of miniature pigs. *Clin Oral Implants Res* 2007;18:662-668.
49. Larsson C, Vult von Steyern P, Sunzel B, Nilner K. All-ceramic two- to five-unit implant-supported reconstructions: a randomized, prospective clinical trial. *Swed Dent J* 2006;30:45-53.
50. Oliva J, Oliva X, Oliva DJ. One-year follow-up of first consecutive 100 zirconium dental implants in humans: a comparison of two different rough surfaces. *Int J Oral Maxillofac Implants* 2007;22: 430-435.
51. Oliva J, Oliva X, Oliva DJ. Zirconia implants and all-ceramic restorations for the esthetic replacement of the maxillary central incisors. *Eur J Esthet Dent* 2008;2:174-185.
52. Kois JC, Kan JY. Predictable peri-implant gingival aesthetics: surgical and prosthodontic rationales. *Pract Proced Aesthet Dent* 2001;13:691-698; quiz 700, 721-722.

Copyright of European Journal of Esthetic Dentistry is the property of Quintessence Publishing Company Inc. and its content may not be copied or emailed to multiple sites or posted to a listserv without the copyright holder's express written permission. However, users may print, download, or email articles for individual use.